



Delgado, V., Bucciarelli-Ducci, C., & Bax, J. J. (2016). Diagnostic and prognostic roles of echocardiography and cardiac magnetic resonance. *Journal of Nuclear Cardiology*, 23(6), 1399-1410.
<https://doi.org/10.1007/s12350-016-0595-z>

Peer reviewed version

License (if available):
Unspecified

Link to published version (if available):
[10.1007/s12350-016-0595-z](https://doi.org/10.1007/s12350-016-0595-z)

[Link to publication record in Explore Bristol Research](#)
PDF-document

This is the accepted author manuscript (AAM). The final published version (version of record) is available online via Springer Link at <https://doi.org/10.1007/s12350-016-0595-z>. Please refer to any applicable terms of use of the publisher.

University of Bristol - Explore Bristol Research

General rights

This document is made available in accordance with publisher policies. Please cite only the published version using the reference above. Full terms of use are available:
<http://www.bristol.ac.uk/red/research-policy/pure/user-guides/ebr-terms/>

Theme: Sudden Cardiac Death

Title: Diagnostic and prognostic role of echocardiography and cardiac magnetic resonance

Authors: Victoria Delgado, MD, PhD;¹ Chiara Bucciarelli-Ducci, MD, PhD;^{2,3} Jeroen J Bax, MD, PhD¹

From: ¹Department of Cardiology, Heart & Lung Center, Leiden University Medical Center, Leiden, The Netherlands; ²Bristol Heart Institute, University Hospitals Bristol NHS Foundation Trust, Bristol, United Kingdom; ³Clinical Research and Imaging Centre (CRIC) Bristol, University of Bristol, Bristol, United Kingdom.

Word count: 3532

Short title: Echo and CMR in SCD

Author for correspondence: Jeroen J Bax, MD, PhD; Department of Cardiology, Heart & Lung Center, Leiden University Medical Center, Albinusdreef 2 2300 RC Leiden, The Netherlands; Tel: +31 71 526 2020; FAX: + 31 71 526 6809; e-mail: j.j.bax@lumc.nl

Abstract

Accurate prediction of sudden cardiac death due to ventricular arrhythmia remains challenging. Left ventricular ejection fraction has shown an association with increased risk of ventricular arrhythmias and is included in the recommendations for implantable cardioverter defibrillator as primary prevention. However, left ventricular ejection fraction may be normal in a large number of patients who are risk of ventricular arrhythmias.

Echocardiography remains the imaging technique of first choice to rule out the presence of structural heart disease and assess left and right ventricular function. Advances in strain echocardiography and cardiac magnetic resonance have provided important insights into the mechanisms of ventricular arrhythmias and will be summarized in this review.

Abbreviations:

ARVC	arrhythmogenic right ventricular cardiomyopathy
CI	confidence interval
CMR	cardiac magnetic resonance
GLS	global longitudinal strain
HR	hazard ratio
ICD	implantable cardioverter defibrillator
LGE	late gadolinium enhancement
LV	left ventricular
LVEF	left ventricular ejection fraction
SCD	sudden cardiac death

INTRODUCTION

Accurate prediction of sudden cardiac death (SCD) due to ventricular arrhythmia remains challenging. Predictive models should take into consideration the interaction between vulnerable substrates, defined by the presence of genetic or acquired electrical, functional or structural heart disease, and the multiple transient factors (such as ischemia, catecholamine or electrolyte dysregulations) that may precipitate the ventricular arrhythmia, making almost impossible to obtain one common predictive model for all patients, including individuals without known heart disease. Of the total number of SCD events, almost 50% occur in subjects without known heart disease.¹ However, many of those individuals have subclinical coronary artery disease and accordingly, risk-profiling strategies that promote preventive and life-style modification therapies that reduce the risk of coronary artery disease have been encouraged.² In patients with known ischemic heart disease and dilated cardiomyopathy, left ventricular ejection fraction (LVEF) has consistently shown an association with increased risk of ventricular arrhythmias and therefore, this variable is included in the recommendations for implantable cardioverter defibrillator (ICD) as primary prevention (class I).³ However, one third of these patients do not develop ventricular arrhythmias after ICD implantation.⁴ Finally, in patients with inheritable arrhythmogenic diseases, LVEF may be preserved in a large majority of patients and other variables such as duration of the corrected QT interval (in long QT syndrome), interventricular septum thickness (in hypertrophic cardiomyopathy) or right ventricular aneurysms (in arrhythmogenic dysplasia of the right ventricle) have been included in the predictive models.³

Cardiac imaging has developed several indices beyond LVEF that permit the identification of patients at high risk for SCD. Echocardiography remains the imaging technique of first choice to rule out the presence of structural heart disease and assess left and right ventricular function. Advances in strain imaging have provided important insights into the dispersion of the mechanical activation throughout the left ventricle and the presence of heterogeneous regional function that may increase the risk of ventricular arrhythmias.⁵⁻⁸ Furthermore, cardiac magnetic resonance (CMR) is currently considered the reference standard for the measurement of the cardiac chamber dimensions and function and provides the unique opportunity of non-invasive myocardial tissue characterisation by identifying the presence and extent of myocardial oedema/inflammation, as well as focal, replacement and interstitial myocardial fibrosis which can be a substrate for arrhythmia.

This review article provides an overview on current evidence showing the additional role of advanced echocardiography and CMR techniques to select patients for ICD implantation for primary prevention. Several echocardiographic and CMR-derived parameters characterizing the arrhythmogenic substrate and transient factors that may increase arrhythmogenicity in ischemic and non-ischemic cardiomyopathies will be reviewed.

Ischemic cardiomyopathy

In ischemic cardiomyopathy, the most frequent underlying mechanism of ventricular arrhythmia/fibrillation is re-entry. The presence of unexcitable dense scar tissue (core infarct) forms an area of fixed conduction block whereas the surrounding areas with viable myocardium intermingled with fibrous tissue (border or peri-infarct zone) increase the non-uniform anisotropy, favours electrical uncoupling and leads to areas of unidirectional

conduction block and slow conduction forming the substrate for re-entry.⁹ Ischemia acts as a trigger of re-entry by enhancing the electrical heterogeneity of the tissue, prolonging the duration of the action potential, influencing the calcium handling and myocyte membrane properties, reducing the cellular coupling and inducing redistribution of connexines.⁹ Furthermore, sympathetic innervation plays a role in the development of ventricular arrhythmias and it has been shown that patients with ischemic heart disease and large mismatch between the denervated ventricular myocardium and viable myocardium have high risk of ventricular arrhythmic events.⁹ Although, LVEF remains the main parameter to consider ischemic heart failure patients for ICD in primary prevention, it does not reflect the complexity of the arrhythmogenic substrate and transient factors that may trigger the arrhythmias. While late-gadolinium contrast-enhanced (LGE) CMR provides high-spatial resolution data to characterize the infarct tissue and the components of the arrhythmogenic substrate (infarct core and border zone), several advanced echocardiographic parameters that characterize the functional properties of that substrate and have been associated with the increased risk of ventricular arrhythmias, have been proposed (Table 1).

In patients with myocardial infarction, gadolinium-based contrast agents accumulate in the increased extracellular space with a subendocardial or transmural distribution within the left ventricular wall reflecting the ischemic-necrotic wave-front phenomenon during myocardial infarction. On T1-weighted CMR acquisitions, myocardial scarring appears hyperintense (white) in contrast to the normal viable myocardium (Figure 1). Detection and quantification of myocardial fibrosis with LGE CMR has been associated with the occurrence of ventricular arrhythmias in patients with ischemic heart disease.¹⁰⁻¹⁵ Scott et al demonstrated in 64 patients with known coronary artery disease who underwent LGE CMR prior to ICD implantation that an increasing number of LV segments with transmural myocardial

infarction was associated with increased risk of having appropriate ICD shock during follow-up (HR 1.48, 95% CI 1.18-1.84, $p=0.001$) whereas LVEF was not.¹⁵ Furthermore, based on different thresholds of signal intensity compared to normal myocardium (lowest signal) or the infarct core (highest signal), the tissue heterogeneity of the scarred myocardium can be assessed with LGE CMR. The border or peri-infarct zone shows characteristically lower signal intensity than the infarct core but higher than the normal myocardium. This tissue heterogeneity has been associated with the occurrence of ventricular arrhythmias.^{13, 14} In 91 ischemic heart failure patients receiving an ICD, each 10 g increase in peri-infarct zone was independently associated with the occurrence of ventricular arrhythmias (HR 1.49, 95% CI 1.01-2.20; $p=0.04$) whereas LVEF and total infarct size were not associated.¹³ In addition, the analysis of the peri-infarct zone with LGE CMR permits the identification of conduction channels (critical isthmus of most ventricular arrhythmias), having important implications for ablation of ventricular tachycardia.^{16, 17} These channels consist of bundles of viable myocardium surrounded by compact scar tissue that connect with normal myocardium by at least one side of the of the scar and have characteristically a lower signal intensity than the infarct core on LGE CMR images. These structures have been more frequently identified in patients with ischemic cardiomyopathy and ventricular arrhythmias as compared with patients without arrhythmias (88% vs. 33%, $pp<0.001$).¹⁷ The 3-dimensional reconstruction of the myocardial scar can be merged with electroanatomical mapping and facilitate the ablation procedures by non-invasively visualizing the critical isthmus.¹⁶

The electrophysiological properties of the myocardial scar may change over time and may be influenced by changes in the composition of the extracellular matrix or the presence of ischemia.^{18, 19} For example, the presence of iron deposition in myocardial infarction has been associated with prolonged inflammation, long corrected QT interval, isolated late potentials

and LV remodeling.²⁰ Iron deposits are visualized on balanced steady-state free precession CMR sequences as hypointense cores and have been shown to provide incremental value to LVEF to predict ventricular arrhythmias (area under the curve 0.68 for LVEF alone, 0.87 for LVEF + hypointense cores).¹⁸ Furthermore, vasodilator stress CMR perfusion demonstrated the complementary prognostic value of reversible perfusion defects (ischemia) to the presence of LGE.¹⁹ In 254 patients with suspected or known coronary artery disease (22% with prior myocardial infarction), the presence of reversible perfusion defects was associated with a 3-fold increased risk of cardiac death after adjusting for presence of LGE, age and gender.¹⁹

Advanced echocardiography can also assess the tissue heterogeneity of myocardial infarction focusing on the mechanical and electrical properties. Echocardiographic speckle tracking analysis informs about the deformational capacity of the LV myocardium, representing the contractile status of the myocardium. The 3-dimensional disposition of the myocardial fibers changing continuously from a right-handed helix in the sub-endocardium to a left-handed helix in the subepicardium determines the specific deformation of the left ventricle: shortening-lengthening in the longitudinal and circumferential directions and thickening-thinning in the radial direction.²¹ Myocardial infarction will alter this disposition by the deposition of collagen fibers, scar formation and remodeling increasing the functional heterogeneity of the myocardial tissue of the core infarct, the peri-infarct and the remote zone. The magnitude of global and regional LV longitudinal strain assessed with speckle tracking echocardiography has been associated with the risk of developing ventricular arrhythmias.^{5, 8} In 988 patients after acute myocardial infarction who were followed-up for a median of 28 months, the occurrence of the composite endpoint (SCD, ventricular arrhythmias or appropriate ICD shocks) was documented in 34 (3.4%) patients.⁵ In this

population, Erbsoll et al showed that LV global longitudinal strain (GLS) was independently associated with the occurrence of the composite endpoint (hazard ratio [HR]: 1.24; 95% confidence interval [CI]: 1.10 to 1.40; $p=0.0004$) (Figure 1). More specifically, regional LV longitudinal strain may better characterize the function of the infarct core, border zone and remote zone. Using regional LV longitudinal strain, Ng et al evaluated the prognostic value of the longitudinal strain of the border zone in 424 patients with ischemic heart disease recipients of an ICD.⁸ The infarct core zone was defined by LV segments with a value of regional longitudinal strain of $>-5\%$ and the border zone was formed by all the surrounding segments immediately adjacent to the infarct segments. During a median follow-up of 24 months, 95 (22%) patients had appropriate ICD shocks. When the population was dichotomized according to the median value of longitudinal strain of the border zone ($\leq -9.9\%$ versus $>-9.9\%$), patients with values $\leq -9.9\%$ (more preserved function) showed less frequently appropriate ICD shocks compared with their counterparts (8%, 11% and 14% at 1, 2 and 3 years follow-up compared with a respective 15%, 21% and 25%, respectively; log-rank $p=0.008$).⁸ On multivariate analysis, each 1% deterioration in longitudinal strain of the LV segments of the border zone was independently associated with 1.22 increased HR of having ventricular arrhythmias (95% CI 1.09-1.36; $p<0.001$).

In addition, the dispersion of the LV mechanical activation measured with speckle tracking echocardiography as the standard deviation of the time to peak longitudinal strain of 16 LV segments has been proposed as a surrogate to characterize the tissue heterogeneity that may predispose to ventricular arrhythmias (Figure 1).⁶ In a prospective multi-center study including 569 patients who survived >40 days after an acute myocardial infarction (47% with ST-segment elevation myocardial infarction), the prognostic value of LV mechanical dispersion was assessed.⁶ During a follow-up of 30 months, 15 (3%) patients presented with

ventricular arrhythmias. Each 10 ms increase in LV mechanical dispersion was associated with increased risk of ventricular arrhythmias at follow-up (HR 1.7, 95% CI 1.2–2.5; $p<0.01$), whereas LV GLS was not significantly associated. In the study by Ersboll et al above mentioned, LV mechanical dispersion was also associated with increased risk of ventricular arrhythmias (each 10 ms increase: HR 1.15, 95% CI 1.01–1.31; $p=0.032$).⁵ It has been suggested that LV mechanical dispersion may become more relevant than LV GLS in populations with a history of myocardial infarction.⁷ Indeed, LV mechanical dispersion may be a consequence of scar tissue formation and collagen deposition and may promote itself ongoing ventricular remodeling and fibrosis, particularly in the infarct and border zones. In 206 patients with prior myocardial infarction (median myocardial infarction age, 6.2 years), increasing LV mechanical dispersion was associated with increased risk of ventricular arrhythmias independently of LV GLS (HR 1.12, 95% CI 1.06–1.18; $p<0.001$).⁷

Furthermore, in ischemic heart failure patients, assessment of myocardial ischemia and viability with dobutamine stress echocardiography is of importance and has been associated with the occurrence of ventricular arrhythmias. In 90 patients with ischemic heart disease and treated with an ICD for primary or secondary prevention, the presence of inducible ischemia during dobutamine stress echocardiography was associated with 2-fold increased risk of death or appropriate ICD therapy at follow-up (95% CI, 1.2–3.5; $p<0.001$).²² Revascularization of ischemic myocardium has demonstrated to reduce the risk of arrhythmic events.²³

Non-ischemic cardiomyopathies

Reduction of LVEF in the absence of significant coronary artery disease, valvular heart disease, hypertension or congenital heart disease, defines non-ischemic cardiomyopathy and

can be caused by primary disorders of the myocardium or secondary to systemic diseases that cause myocardial damage.²⁴ The most frequent form is dilated cardiomyopathy, with a yearly incidence of 0.57 cases/100 000 per year among children and 7 cases/100 000 per year among adults.²⁴ Familial dilated cardiomyopathy may be observed in 20-48% and frequently has an autosomal-dominant inheritance. Myocarditis, toxicity-related myocardial damage, metabolic disturbance storage diseases and infiltrative diseases are other causes of non-ischemic cardiomyopathy. Patients with non-ischemic cardiomyopathy have an increased risk of ventricular arrhythmias and SCD and the efficacy of ICD to improve long-term outcome in primary prevention has been shown in several randomized trials.^{25, 26} Evaluation of arrhythmogenic substrate with CMR and echocardiography may refine risk stratification in patients with non-ischemic cardiomyopathy. Replacement fibrosis assessed with LGE CMR and mechanical and electrical tissue heterogeneity using speckle tracking echocardiography have been associated with increased risk of ventricular arrhythmias and SCD (Table 2).²⁷⁻⁴²

The association between the presence of LGE (replacement fibrosis) and risk of SCD, aborted SCD or appropriate ICD therapy for ventricular tachycardia was demonstrated in a recent meta-analysis of 7 studies including 1194 patients with non-ischemic cardiomyopathy (odds ratio 5.32; 95% CI 3.45-8.2; $p < 0.001$).⁴³ Each type of non-ischemic cardiomyopathy may show a distinct spatial distribution of replacement fibrosis on LGE CMR (Figure 2). In dilated cardiomyopathy, 30% of patients may show septal mid-wall fibrosis.³² In myocarditis, LGE distribution is typically epicardial, particularly in the inferolateral wall or septum.³⁵ Cardiac sarcoidosis and Anderson-Fabry's disease typically show midwall LGE in the basal inferolateral segments while in Duchenne muscular dystrophy the distribution of LGE is typically subepicardial affecting the lateral segments.³⁷⁻³⁹ Diffuse and patchy distribution of

LGE or more typically circumferential subendocardial distribution of LGE can be observed in cardiac amyloidosis.⁴⁴ In contrast to ischemic cardiomyopathy, the different studies evaluating the role of LGE CMR for risk stratification of patients with non-ischemic cardiomyopathy have focused mainly on the presence of LGE (Table 2).²⁷⁻⁴² Furthermore, LGE CMR permits characterization of the border zone which may include isthmus sites of ventricular tachycardia in non-ischemic cardiomyopathy patients.⁴⁵

Few studies have associated echocardiographic global LV longitudinal strain and mechanical dispersion (as surrogates of myocardial fibrosis and slow conduction) with ventricular arrhythmias and SCD.^{41, 42} In 100 patients with sarcoidosis who were followed-up during a median of 35 months, Joyce et al demonstrated that global LV longitudinal strain was independently associated with a 1.4-fold increased risk for the combined end point (all-cause mortality, heart failure hospitalization, device implantation, new arrhythmias and development of cardiac sarcoidosis).⁴¹ In 94 patients with non-ischemic dilated cardiomyopathy, Haugaa and colleagues demonstrated the prognostic value of global LV longitudinal strain and mechanical dispersion.⁴² During a median follow-up, 13% of patients presented with sustained ventricular tachycardia or cardiac arrest. Each 1% worsening in global LV longitudinal strain and each 10 ms increase in mechanical dispersion were both independently associated with a 1.2-fold increased risk of ventricular arrhythmias or cardiac arrest ($p=0.002$ for both).⁴²

Inheritable arrhythmogenic diseases

Hypertrophic cardiomyopathy is the most frequent genetic heart disease, usually caused by mutations of genes encoding sarcomeric proteins, transmitted with an autosomal dominant inheritance but with incomplete penetrance and variable expression.^{46, 47} The diagnosis is

based on the presence of abnormally increased LV wall thickness (≥ 15 mm) by any imaging modality nor explained by loading conditions and in the absence of other diseases associated with LV hypertrophy (Figure 3).⁴⁸ The arrhythmogenic substrate is characterized by myocyte disarray and myocardial fibrosis while microvascular dysfunction, ischemia and sympathetic innervation disturbances that may influence the arrhythmogenic substrate triggering the occurrence of ventricular arrhythmias. Non-sustained ventricular arrhythmias have been reported in 25% of patients during ambulatory electrocardiographic monitoring⁴⁹ and the prevalence increases with LV wall thickness and the presence of replacement fibrosis on LGE CMR.⁵⁰ The annual incidence of SCD is 0.8%, with the highest prevalence among young patients.^{51, 52} The 2014 European Society of Cardiology guidelines on the diagnosis and management of patients with hypertrophic cardiomyopathy proposed an algorithm to calculate the risk of SCD.⁴⁶ Maximum LV wall thickness, maximum LV outflow tract gradient (at rest and during Valsalva manoeuvres) and left atrial size were included in the algorithm and can be assessed with echocardiography. Cine CMR can also quantify LV wall thickness and left atrial dimensions however quantification of the LV outflow tract obstruction is not routinely assessed. Replacement fibrosis on LGE CMR has been described in 65% of patients (range 33-84%) and is typically distributed following a patchy mid-wall pattern in areas of hypertrophy and at the insertion points of the right ventricle (Figure 3).⁵³ In a recent large registry including 1293 patients with hypertrophic cardiomyopathy, each 10% increase in LGE was independently associated with increased risk of SCD events (HR 1.46, 95% CI 1.12-1.92; $p=0.002$).⁵⁴ The addition of LGE to a SCD event risk model resulted in enhanced integrated discrimination improvement (56.5%) and net reclassification improvement (12.9%). A recent meta-analysis of 6 studies including 3067 patients with hypertrophic cardiomyopathy evaluated with LGE CMR (54% showing LGE) demonstrated that the

incidence of SCD events was significantly increased among those patients with LGE compared with patients without (odds ratio 2.52, 95% CI 1.44-4.4; $p=0.001$).⁵⁵ However, meta-regression analysis showed that the extent of LGE was not significantly associated with SCD events risk ($p=0.35$) probably due to the inclusion of 5 studies that included patients with a mean LGE extent $<10\%$.^{54, 56-59}

Speckle tracking echocardiographic LV strain analysis has demonstrated to correlate with the amount of replacement fibrosis in hypertrophic cardiomyopathy patients and therefore it could be hypothesized that the assessment of LV strain may be also associated with increased risk of ventricular arrhythmias (Figure 4).⁶⁰ In 92 hypertrophic cardiomyopathy patients undergoing ICD implantation, Debonnaire et al showed that global LV longitudinal strain measured with speckle tracking echocardiography was independently associated with occurrence of appropriate ICD therapy at follow-up (HR 1.15, 95% CI 1.02-1.3; $p=0.03$).⁶¹

Arrhythmogenic right ventricular cardiomyopathy (ARVC) is also an autosomal dominant inheritance disease with variable penetrance and phenotype expression characterized by replacement of ventricular myocardium by fibrous and fatty tissue.⁶² Sustained monomorphic ventricular tachycardia with left bundle branch block morphology is the most frequent arrhythmia and is usually observed at advanced stages of the disease whereas ventricular fibrillation may occur at any phase of the disease. The imaging criteria that suggest ARVC include right ventricular dilatation and regional right ventricular wall motion abnormalities (aneurysms).⁶² CMR is considered the reference standard for right ventricular volumes quantification and its high spatial resolution permits better identification of right ventricular aneurysms (Figure 5). Two-dimensional echocardiography provides several measurements to accurately estimate the RV dimensions, and with the use of intravenous

contrast, the regional wall motion abnormalities can be better visualized. However, it has been shown that echocardiography had lower diagnostic performance compared with CMR.⁶³ Although assessment of LGE with CMR in ARVC is challenging due to the thin right ventricular walls and the low specificity (as it can also be observed in other cardiomyopathies that resemble ARVC such as cardiac sarcoidosis), right ventricular LGE can be observed in 88% of patients.⁶⁴ In a recent study including 69 patients with ARVC, the presence of abnormalities on CMR (right ventricular dilatation, wall motion abnormalities, LGE or LV and biventricular involvement) was associated with development of ventricular arrhythmias; specifically the presence of right ventricular LGE was only observed in patients presenting with arrhythmic events.⁶⁵ Assessment of global LV longitudinal strain with speckle tracking echocardiography has demonstrated that LV involvement in ARVC patients demonstrated by impaired global LV longitudinal strain was independently associated with the occurrence of ventricular tachycardia, SCD and appropriate ICD therapies.⁶⁶ If confirmed in larger studies, the results may have important implications since in many ARVC patients LV involvement occurs at a late stage of the disease and earlier detection of LV dysfunction may identify the patients who may potentially benefit from an ICD.

Finally, primary electric disorders or channelopathies, such as long QT syndrome, Wolff-Parkinson-White syndrome or Brugada syndrome are characterized by preserved LVEF without structural abnormalities. The prolongation of the action potential and repolarization that occur in these disorders may increase the risk of afterdepolarizations and polymorphic ventricular arrhythmias. Speckle tracking echocardiography has demonstrated to identify mechanical disturbances as a consequence of the electric derangements.⁶⁷ Particularly, in long QT syndrome, LV mechanical dispersion (calculated as the differences in time to regional peak strain measured in the sub- and the midmyocardium) was longer in

symptomatic patients compared with asymptomatic carriers (45 ± 13 ms vs. 27 ± 12 ms and 46 ± 22 ms vs. 26 ± 21 ms, respectively; $p<0.001$ for both).⁶⁷ There is limited literature on the role of CMR in this patient group. In a cohort of 81 patients with genetically positive Brugada syndrome, CMR demonstrated changes in RV ejection fraction and volumes compared to patients without the mutation.⁶⁸

Conclusions

Left ventricular ejection fraction assessed with any imaging technique remains as an important criterion to identify the patients at risk of having ventricular arrhythmias or SCD.³ However, a significant proportion of patients with reduced LVEF who receive an ICD for primary prevention may not experience an appropriate therapy. In contrast, patients with relatively preserved LVEF or patients without structural heart disease and normal LVEF may experience life-threatening arrhythmias. Advanced echocardiographic imaging techniques evaluating the active deformation of the myocardium provided the incremental value over LVEF for risk stratification in a variety of patients with cardiac disease. Cardiac magnetic resonance and particularly, the use of LGE have provided further characterization of the arrhythmogenic substrate with important prognostic and therapeutic implications. Current guidelines support the role of these imaging techniques to accurately assess patients at risk of SCD.

Conflict of interest

The Department of Cardiology received research grants from Biotronik, Edwards Lifesciences, Medtronic, Boston Scientific. Victoria Delgado received speaker fees from Abbott Vascular.

References

1. Myerburg RJ, Kessler KM, Castellanos A. Sudden cardiac death. Structure, function, and time-dependence of risk. *Circulation* 1992;85:12-10.
2. Perk J, De Backer G, Gohlke H, Graham I, Reiner Z, Verschuren M et al. European Guidelines on cardiovascular disease prevention in clinical practice (version 2012). The Fifth Joint Task Force of the European Society of Cardiology and Other Societies on Cardiovascular Disease Prevention in Clinical Practice (constituted by representatives of nine societies and by invited experts). *Eur Heart J* 2012;33:1635-1701.
3. Priori SG, Blomstrom-Lundqvist C, Mazzanti A, Blom N, Borggrefe M, Camm J et al. 2015 ESC Guidelines for the management of patients with ventricular arrhythmias and the prevention of sudden cardiac death: The Task Force for the Management of Patients with Ventricular Arrhythmias and the Prevention of Sudden Cardiac Death of the European Society of Cardiology (ESC) Endorsed by: Association for European Paediatric and Congenital Cardiology (AEPC). *Eur Heart J* 2015;36:2793-2867.
4. Moss AJ, Greenberg H, Case RB, Zareba W, Hall WJ, Brown MW et al. Long-term clinical course of patients after termination of ventricular tachyarrhythmia by an implanted defibrillator. *Circulation* 2004;110:3760-3765.
5. Erbsoll M, Valeur N, Andersen MJ, Mogensen UM, Vinther M, Svendsen JH et al. Early echocardiographic deformation analysis for the prediction of sudden cardiac death and life-threatening arrhythmias after myocardial infarction. *JACC Cardiovasc Imaging* 2013;6:851-860.
6. Haugaa KH, Grenne BL, Eek CH, Erbsoll M, Valeur N, Svendsen JH et al. Strain echocardiography improves risk prediction of ventricular arrhythmias after myocardial infarction. *JACC Cardiovasc Imaging* 2013;6:841-850.
7. Leong DP, Hoogslag GE, Piers SR, Hoke U, Thijssen J, Marsan NA et al. The relationship between time from myocardial infarction, left ventricular dyssynchrony, and the risk for ventricular arrhythmia: speckle-tracking echocardiographic analysis. *J Am Soc Echocardiogr* 2015;28:470-477.
8. Ng AC, Bertini M, Borleffs CJ, Delgado V, Boersma E, Piers SR et al. Predictors of death and occurrence of appropriate implantable defibrillator therapies in patients with ischemic cardiomyopathy. *Am J Cardiol* 2010;106:1566-1573.
9. Bertini M, Schalij MJ, Bax JJ, Delgado V. Emerging role of multimodality imaging to evaluate patients at risk for sudden cardiac death. *Circ Cardiovasc Imaging* 2012;5(4):525-535.
10. Bello D, Fieno DS, Kim RJ, Pereles FS, Passman R, Song G et al. Infarct morphology identifies patients with substrate for sustained ventricular tachycardia. *J Am Coll Cardiol* 2005;45:1104-1108.
11. Boye P, Abdel-Aty H, Zacharzowsky U, Bohl S, Schwenke C, van der Geest RJ et al. Prediction of life-threatening arrhythmic events in patients with chronic myocardial infarction by contrast-enhanced CMR. *JACC Cardiovasc Imaging* 2011;4:871-879.
12. Lee DC, Goldberger JJ. CMR for sudden cardiac death risk stratification: are we there yet? *JACC Cardiovasc Imaging* 2013;6:345-348.

13. Roes SD, Borleffs CJ, van der Geest RJ, Westenberg JJ, Marsan NA, Kaandorp TA et al. Infarct tissue heterogeneity assessed with contrast-enhanced MRI predicts spontaneous ventricular arrhythmia in patients with ischemic cardiomyopathy and implantable cardioverter-defibrillator. *Circ Cardiovasc Imaging* 2009;2:183-190.
14. Schmidt A, Azevedo CF, Cheng A, Gupta SN, Bluemke DA, Foo TK et al. Infarct tissue heterogeneity by magnetic resonance imaging identifies enhanced cardiac arrhythmia susceptibility in patients with left ventricular dysfunction. *Circulation* 2007;115:2006-2014.
15. Scott PA, Morgan JM, Carroll N, Murday DC, Roberts PR, Peebles CR et al. The extent of left ventricular scar quantified by late gadolinium enhancement MRI is associated with spontaneous ventricular arrhythmias in patients with coronary artery disease and implantable cardioverter-defibrillators. *Circ Arrhythm Electrophysiol* 2011;4:324-330.
16. Fernandez-Armenta J, Berruezo A, Andreu D, Camara O, Silva E, Serra L et al. Three-dimensional architecture of scar and conducting channels based on high resolution ce-CMR: insights for ventricular tachycardia ablation. *Circ Arrhythm Electrophysiol* 2013;6:528-537.
17. Perez-David E, Arenal A, Rubio-Guivernau JL, del Castillo R, Atea L, Arbelo E et al. Noninvasive identification of ventricular tachycardia-related conducting channels using contrast-enhanced magnetic resonance imaging in patients with chronic myocardial infarction: comparison of signal intensity scar mapping and endocardial voltage mapping. *J Am Coll Cardiol* 2011;57:184-194.
18. Cokic I, Kali A, Yang HJ, Yee R, Tang R, Tighiouart M et al. Iron-Sensitive Cardiac Magnetic Resonance Imaging for Prediction of Ventricular Arrhythmia Risk in Patients With Chronic Myocardial Infarction: Early Evidence. *Circ Cardiovasc Imaging* 2015;8 in press.
19. Steel K, Broderick R, Gandla V, Larose E, Resnic F, Jerosch-Herold M et al. Complementary prognostic values of stress myocardial perfusion and late gadolinium enhancement imaging by cardiac magnetic resonance in patients with known or suspected coronary artery disease. *Circulation* 2009;120:1390-1400.
20. Kali A, Kumar A, Cokic I, Tang RL, Tsaftaris SA, Friedrich MG et al. Chronic manifestation of postreperfusion intramyocardial hemorrhage as regional iron deposition: a cardiovascular magnetic resonance study with ex vivo validation. *Circ Cardiovasc Imaging* 2013;6:218-228.
21. Geyer H, Caracciolo G, Abe H, Wilansky S, Carerj S, Gentile F et al. Assessment of myocardial mechanics using speckle tracking echocardiography: fundamentals and clinical applications. *J Am Soc Echocardiogr* 2010;23:351-369.
22. Elhendy A, Chapman S, Porter TR, Windle J. Association of myocardial ischemia with mortality and implantable cardioverter-defibrillator therapy in patients with coronary artery disease at risk of arrhythmic death. *J Am Coll Cardiol* 2005;46:1721-1726.
23. van der Burg AE, Bax JJ, Boersma E, Pauwels EK, van der Wall EE, Schalij MJ. Impact of viability, ischemia, scar tissue, and revascularization on outcome after aborted sudden death. *Circulation* 2003;108:1954-1959.
24. Jefferies JL, Towbin JA. Dilated cardiomyopathy. *Lancet* 2010;375:752-762.

25. Bardy GH, Lee KL, Mark DB, Poole JE, Packer DL, Boineau R et al. Amiodarone or an implantable cardioverter-defibrillator for congestive heart failure. *N Engl J Med* 2005;352:225-237.
26. Kadish A, Dyer A, Daubert JP, Quigg R, Estes NA, Anderson KP et al. Prophylactic defibrillator implantation in patients with nonischemic dilated cardiomyopathy. *N Engl J Med* 2004;350:2151-2158.
27. Wu KC, Weiss RG, Thiemann DR, Kitagawa K, Schmidt A, Dalal D et al. Late gadolinium enhancement by cardiovascular magnetic resonance heralds an adverse prognosis in nonischemic cardiomyopathy. *J Am Coll Cardiol* 2008;51:2414-2421.
28. Iles L, Pfluger H, Lefkovits L, Butler MJ, Kistler PM, Kaye DM et al. Myocardial fibrosis predicts appropriate device therapy in patients with implantable cardioverter-defibrillators for primary prevention of sudden cardiac death. *J Am Coll Cardiol* 2011;57:821-828.
29. Lehrke S, Lossnitzer D, Schob M, Steen H, Merten C, Kemmling H et al. Use of cardiovascular magnetic resonance for risk stratification in chronic heart failure: prognostic value of late gadolinium enhancement in patients with non-ischaemic dilated cardiomyopathy. *Heart* 2011;97:727-732.
30. Gao P, Yee R, Gula L, Krahn AD, Skanes A, Leong-Sit P et al. Prediction of arrhythmic events in ischemic and dilated cardiomyopathy patients referred for implantable cardiac defibrillator: evaluation of multiple scar quantification measures for late gadolinium enhancement magnetic resonance imaging. *Circ Cardiovasc Imaging* 2012;5:448-456.
31. Muller KA, Muller I, Kramer U, Kandolf R, Gawaz M, Bauer A et al. Prognostic value of contrast-enhanced cardiac magnetic resonance imaging in patients with newly diagnosed non-ischemic cardiomyopathy: cohort study. *PLoS One* 2013;8:e57077.
32. Gulati A, Jabbour A, Ismail TF, Guha K, Khwaja J, Raza S et al. Association of fibrosis with mortality and sudden cardiac death in patients with nonischemic dilated cardiomyopathy. *JAMA* 2013;309:896-908.
33. Neilan TG, Coelho-Filho OR, Danik SB, Shah RV, Dodson JA, Verdini DJ et al. CMR quantification of myocardial scar provides additive prognostic information in nonischemic cardiomyopathy. *JACC Cardiovasc Imaging* 2013;6:944-954.
34. Masci PG, Doulaptsis C, Bertella E, Del Torto A, Symons R, Pontone G et al. Incremental prognostic value of myocardial fibrosis in patients with non-ischemic cardiomyopathy without congestive heart failure. *Circ Heart Fail* 2014;7:448-456.
35. Grun S, Schumm J, Greulich S, Wagner A, Schneider S, Bruder O et al. Long-term follow-up of biopsy-proven viral myocarditis: predictors of mortality and incomplete recovery. *J Am Coll Cardiol* 2012;59:1604-1615.
36. Mello RP, Szarf G, Schwartzman PR, Nakano EM, Espinosa MM, Szejnfeld D et al. Delayed enhancement cardiac magnetic resonance imaging can identify the risk for ventricular tachycardia in chronic Chagas' heart disease. *Arq Bras Cardiol* 2012;98:421-430.
37. Kramer J, Niemann M, Stork S, Frantz S, Beer M, Ertl G et al. Relation of burden of myocardial fibrosis to malignant ventricular arrhythmias and outcomes in Fabry disease. *Am J Cardiol* 2014;114:895-900.

38. Florian A, Ludwig A, Engelen M, Waltenberger J, Rosch S, Sechtem U et al. Left ventricular systolic function and the pattern of late-gadolinium-enhancement independently and additively predict adverse cardiac events in muscular dystrophy patients. *J Cardiovasc Magn Reson* 2014;16:81.
39. Greulich S, Deluigi CC, Gloekler S, Wahl A, Zurn C, Kramer U et al. CMR imaging predicts death and other adverse events in suspected cardiac sarcoidosis. *JACC Cardiovasc Imaging* 2013;6:501-511.
40. Murtagh G, Laffin LJ, Beshai JF, Maffessanti F, Bonham CA, Patel AV et al. Prognosis of Myocardial Damage in Sarcoidosis Patients With Preserved Left Ventricular Ejection Fraction: Risk Stratification Using Cardiovascular Magnetic Resonance. *Circ Cardiovasc Imaging* 2016;9:e003738.
41. Joyce E, Ninaber MK, Katsanos S, Debonnaire P, Kamperidis V, Bax JJ et al. Subclinical left ventricular dysfunction by echocardiographic speckle-tracking strain analysis relates to outcome in sarcoidosis. *Eur J Heart Fail* 2015;17:51-62.
42. Haugaa KH, Goebel B, Dahlslett T, Meyer K, Jung C, Lauten A et al. Risk assessment of ventricular arrhythmias in patients with nonischemic dilated cardiomyopathy by strain echocardiography. *J Am Soc Echocardiogr* 2012;25:667-673.
43. Kuruvilla S, Adenaw N, Katwal AB, Lipinski MJ, Kramer CM, Salerno M. Late gadolinium enhancement on cardiac magnetic resonance predicts adverse cardiovascular outcomes in nonischemic cardiomyopathy: a systematic review and meta-analysis. *Circ Cardiovasc Imaging* 2014;7:250-258.
44. Fontana M, Pica S, Reant P, Abdel-Gadir A, Treibel TA, Banyersad SM et al. Prognostic Value of Late Gadolinium Enhancement Cardiovascular Magnetic Resonance in Cardiac Amyloidosis. *Circulation* 2015;132:1570-1579.
45. Piers SR, Tao Q, de Riva SM, Siebelink HM, Schalij MJ, van der Geest RJ et al. CMR-based identification of critical isthmus sites of ischemic and nonischemic ventricular tachycardia. *JACC Cardiovasc Imaging* 2014;7:774-784.
46. Elliott PM, Anastakis A, Borger MA, Borggrefe M, Cecchi F, Charron P et al. 2014 ESC Guidelines on diagnosis and management of hypertrophic cardiomyopathy: the Task Force for the Diagnosis and Management of Hypertrophic Cardiomyopathy of the European Society of Cardiology (ESC). *Eur Heart J* 2014;35:2733-2779.
47. Gersh BJ, Maron BJ, Bonow RO, Dearani JA, Fifer MA, Link MS et al. 2011 ACCF/AHA guideline for the diagnosis and treatment of hypertrophic cardiomyopathy: a report of the American College of Cardiology Foundation/American Heart Association Task Force on Practice Guidelines. *Circulation* 2011;124:e783-e831.
48. Cardim N, Galderisi M, Edvardsen T, Plein S, Popescu BA, D'Andrea A et al. Role of multimodality cardiac imaging in the management of patients with hypertrophic cardiomyopathy: an expert consensus of the European Association of Cardiovascular Imaging Endorsed by the Saudi Heart Association. *Eur Heart J Cardiovasc Imaging* 2015;16:280.
49. Monserrat L, Elliott PM, Gimeno JR, Sharma S, Penas-Lado M, McKenna WJ. Non-sustained ventricular tachycardia in hypertrophic cardiomyopathy: an independent marker of sudden death risk in young patients. *J Am Coll Cardiol* 2003;42:873-879.

50. O'Hanlon R, Grasso A, Roughton M, Moon JC, Clark S, Wage R et al. Prognostic significance of myocardial fibrosis in hypertrophic cardiomyopathy. *J Am Coll Cardiol* 2010;56:867-874.
51. Maron BJ, Spirito P, Shen WK, Haas TS, Formisano F, Link MS et al. Implantable cardioverter-defibrillators and prevention of sudden cardiac death in hypertrophic cardiomyopathy. *JAMA* 2007;298:405-412.
52. O'Mahony C, Elliott PM. Prevention of sudden cardiac death in hypertrophic cardiomyopathy. *Heart* 2014;100:254-260.
53. Rudolph A, Abdel-Aty H, Bohl S, Boye P, Zagrosek A, Dietz R et al. Noninvasive detection of fibrosis applying contrast-enhanced cardiac magnetic resonance in different forms of left ventricular hypertrophy relation to remodeling. *J Am Coll Cardiol* 2009;53:284-291.
54. Chan RH, Maron BJ, Olivotto I, Pencina MJ, Assenza GE, Haas T et al. Prognostic value of quantitative contrast-enhanced cardiovascular magnetic resonance for the evaluation of sudden death risk in patients with hypertrophic cardiomyopathy. *Circulation* 2014;130:484-495.
55. Briasoulis A, Mallikethi-Reddy S, Palla M, Alesh I, Afonso L. Myocardial fibrosis on cardiac magnetic resonance and cardiac outcomes in hypertrophic cardiomyopathy: a meta-analysis. *Heart* 2015;101:1406-1411.
56. Bruder O, Wagner A, Jensen CJ, Schneider S, Ong P, Kispert EM et al. Myocardial scar visualized by cardiovascular magnetic resonance imaging predicts major adverse events in patients with hypertrophic cardiomyopathy. *J Am Coll Cardiol* 2010;56:875-887.
57. Ismail TF, Jabbour A, Gulati A, Mallorie A, Raza S, Cowling TE et al. Role of late gadolinium enhancement cardiovascular magnetic resonance in the risk stratification of hypertrophic cardiomyopathy. *Heart* 2014;100:1851-1858.
58. Maron MS, Appelbaum E, Harrigan CJ, Buros J, Gibson CM, Hanna C et al. Clinical profile and significance of delayed enhancement in hypertrophic cardiomyopathy. *Circ Heart Fail* 2008;1:184-191.
59. Rubinshtein R, Glockner JF, Ommen SR, Araoz PA, Ackerman MJ, Sorajja P et al. Characteristics and clinical significance of late gadolinium enhancement by contrast-enhanced magnetic resonance imaging in patients with hypertrophic cardiomyopathy. *Circ Heart Fail* 2010;3:51-58.
60. Almaas VM, Haugaa KH, Strom EH, Scott H, Smith HJ, Dahl CP et al. Noninvasive assessment of myocardial fibrosis in patients with obstructive hypertrophic cardiomyopathy. *Heart* 2014;100(8):631-638.
61. Debonnaire P, Thijssen J, Leong DP, Joyce E, Katsanos S, Hoogslag GE et al. Global longitudinal strain and left atrial volume index improve prediction of appropriate implantable cardioverter defibrillator therapy in hypertrophic cardiomyopathy patients. *Int J Cardiovasc Imaging* 2014;30:549-558.
62. Marcus FI, McKenna WJ, Sherrill D, Basso C, Bauce B, Bluemke DA et al. Diagnosis of arrhythmogenic right ventricular cardiomyopathy/dysplasia: proposed modification of the task force criteria. *Circulation* 2010;121:1533-1541.

63. Borgquist R, Haugaa KH, Gilljam T, Bundgaard H, Hansen J, Eschen O et al. The diagnostic performance of imaging methods in ARVC using the 2010 Task Force criteria. *Eur Heart J Cardiovasc Imaging* 2014;15:1219-1225.
64. te Riele AS, Tandri H, Bluemke DA. Arrhythmogenic right ventricular cardiomyopathy (ARVC): cardiovascular magnetic resonance update. *J Cardiovasc Magn Reson* 2014;16:50.
65. te Riele AS, Bhonsale A, James CA, Rastegar N, Murray B, Burt JR et al. Incremental value of cardiac magnetic resonance imaging in arrhythmic risk stratification of arrhythmogenic right ventricular dysplasia/cardiomyopathy-associated desmosomal mutation carriers. *J Am Coll Cardiol* 2013;62:1761-1769.
66. Mast TP, Teske AJ, vd Heijden JF, Groeneweg JA, te Riele AS, Velthuis BK et al. Left Ventricular Involvement in Arrhythmogenic Right Ventricular Dysplasia/Cardiomyopathy Assessed by Echocardiography Predicts Adverse Clinical Outcome. *J Am Soc Echocardiogr* 2015;28:1103-1113.
67. Haugaa KH, Amlie JP, Berge KE, Leren TP, Smiseth OA, Edvardsen T. Transmural differences in myocardial contraction in long-QT syndrome: mechanical consequences of ion channel dysfunction. *Circulation* 2010;122:1355-1363.
68. Rudic B, Schimpf R, Veltmann C, Doesch C, Tulumen E, Schoenberg SO et al. Brugada syndrome: clinical presentation and genotype-correlation with magnetic resonance imaging parameters. *Europace* 2015.

Table 1. Cardiac magnetic resonance and echocardiographic parameters (beyond LVEF) associated with ventricular arrhythmias in ischemic heart failure patients.

Imaging technique	Parameter	Evidence
LGE CMR	Infarct size	Increasing number of LV segments with transmural myocardial infarction was associated with increased risk of having appropriate ICD shock (HR 1.48, 95% CI 1.18-1.84, p=0.001). ¹¹
	Border zone	Each 10 g increase in peri-infarct zone was independently associated with the occurrence of ventricular arrhythmias (HR 1.49, 95% CI 1.01-2.20; p=0.04). ¹³
	Conduction channels	Identifiable conduction channels were more frequent among patients with ventricular arrhythmias. ¹⁷
Balanced steady-state free precession CMR	Iron deposits-haemorrhage	The presence of hypointense areas within the infarct core, indicating iron deposits or haemorrhage has incremental value to LVEF to predict the occurrence of ventricular arrhythmias. ¹⁸
Vasodilator stress CMR	Inducible ischemia	The presence of reversible perfusion defects has prognostic value complementary to LGE for prediction of cardiac death ¹⁹
Echocardiography- Speckle tracking	LV GLS	Reduced magnitude of LV GLS was associated with 1.24-fold increase risk of ventricular arrhythmias (95% CI 1.10 to 1.40; p=0.0004) in 988 patients with acute STEMI. ⁵
	LV Longitudinal strain – border zone	Each 1% deterioration in longitudinal strain of the LV segments of the border zone was independently associated ventricular arrhythmias (HR 1.22; 95% CI 1.09-1.36; p<0.001) in 424 patients with chronic IHD. ⁸
	LV mechanical dispersion	Each 10 ms increase in LV mechanical dispersion has been

		<p>associated with increased risk of arrhythmias in:</p> <ul style="list-style-type: none"> • 569 patients with acute STEMI/non-STEMI (HR 1.7)⁶ • 988 patients with acute STEMI (HR 1.15)⁵ • 206 patients with chronic IHD (HR 1.12)⁷
Dobutamine stress echocardiography	Inducible ischemia	<p>The presence of inducible ischemia was associated with ventricular arrhythmias (HR 2.1, 95% CI 1.2–3.5; p<0.001) in 90 patients with chronic IHD.²²</p>

Abbreviations: CI: confidence interval; GLS: global longitudinal strain; HR: hazard ratio; IHD: ischemic heart disease; LV: left ventricular; STEMI: ST-segment elevation acute myocardial infarction.

Table 2. Assessment of arrhythmogenic substrate with CMR and advanced echocardiography in non-ischemic cardiomyopathies.

Imaging technique	Study	No.	Cardiomyopathy	Parameter	Evidence
LGE CMR	Wu et al ²⁷	65	DCM	Presence of LGE	Patients with LGE presented more frequently with cardiac death or appropriate ICD therapy (22% vs. 8%, p=0.03). Presence of LGE was independently associated with heart failure hospitalization, cardiac death or appropriate ICD therapy (HR 8.2, 95% CI 2.2-30.9; p=0.002).
	Iles et al ²⁸	61	NA	Presence of LGE	Patients with LGE showed significantly higher rates of appropriate ICD therapies compared with patients without LGE (29% vs. 0%, p<0.001).
	Lehrke et al ²⁹	184	DCM	Presence of LGE	Presence of LGE was associated with 3.4-fold increased risk of combined end point (cardiac death, appropriate ICD therapy and heart failure hospitalization) (95% CI 1.26-9, p=0.015).
				Extent of LGE	Patients with LGE extending ≥4.4% of the LV mass showed an increased rate in the combined end point.
	Gao et al ³⁰	65	Myocarditis (n=8) Sarcoidosis (n=6) Chemotherapy (n=3) ARVC (n=1) NA (n=47)	Extent of LGE	Patients with scar mass above the median value (20.8 g) showed higher cumulative risk of appropriate ICD therapy, survived cardiac arrest or SCD than their counterparts (HR 1.8, 95% CI 0.4-7.6; p=0.4).
	Muller et al ³¹	185	DCM (n=102) Myocarditis (n=65) HCM (n=15) Storage disease (n=3)	Presence of LGE	Patients with LGE showed higher cumulative 3-year event rates (composite end point including appropriate ICD and sustained ventricular arrhythmias) than their counterparts (67% vs. 27%; p=0.021). However, presence of LGE was not independently associated with outcome (HR 1.1, 95% CI 0.6-2.1; p=0.67).
	Gulati et al ³²	472	DCM	Presence of LGE	Patients with midwall LGE were 5 times more likely to present with SCD or aborted SCD compared with patients without (29.6% vs. 7%). Each 1% increment in LGE extent was independently associated with arrhythmic outcome (HR 1.10, 95% CI 1.05-1.16; p<0.001).
				Extent of LGE	
	Neilan et al ³³	162	NA (infiltrative cardiomyopathy excluded)	Presence of LGE Extent of LGE	Presence of LGE (HR 14, 95% CI 4.4-45.6; p<0.001) and each 1% increment in LGE extent (HR 1.17, 95% CI 1.12-1.22; p<0.0001) were strongly associated with appropriate ICD therapy or non-heart failure cardiac death.
	Masci et al ³⁴	228	DCM Chemotherapy (n=7)	Presence of LGE	Patients with LGE showed 8.3-fold higher risk of aborted SCD versus patients without LGE (95% CI 1.66-41.55; p=0.01).
	Grün et al ³⁵	222	Myocarditis	Presence of LGE	LGE was more frequently observed among patients who presented with

				Extent of LGE	SCD compared with patients without event (100% vs. 43%; p<0.001). Presence of LGE was independently associated with cardiac death (HR 12.8; p<0.01).
Speckle tracking echocardiography	Mello et al ³⁶	41	Chagas cardiomyopathy	Presence of LGE Extent of LGE	The presence of ≥2 LV segments with transmural scar was independently associated with ventricular arrhythmias (relative risk 4.1; 95% CI 1.06-15.68; p=0.04).
	Kramer et al ³⁷	57	Anderson-Fabry's disease	Presence of LGE Progression of LGE	Only patients with LGE presented with ventricular arrhythmic events. Annual increase in fibrosis (LGE) was the only independent predictor of ventricular arrhythmias (p=0.038).
	Florian et al ³⁸	88	Duchenne and Becker muscular dystrophies	Presence of LGE	Presence of transmural LGE was independently associated with heart failure hospitalizations or ventricular arrhythmias (HR 2.89, 95% CI 1.09-7.68; p=0.033).
	Greulich et al ³⁹	155	Sarcoidosis	Presence of LGE	Patients with LGE had 31.6-fold increased risk of presenting with death, aborted SCD or appropriate ICD therapy (p=0.0014).
	Murtagh et al ⁴⁰	205	Sarcoidosis	Presence of LGE Extent of LGE	The annualized rate of death or ventricular tachycardia was significantly higher among patients with LGE compared with patients without (4.93% vs. 0.24%, p<0.05). Each 1% increase in LGE extent resulted in 8% increase in the hazard of death or ventricular tachycardia.
	Joyce et al ⁴¹	100	Sarcoidosis	Global LV longitudinal strain	Global LV longitudinal strain was independently associated with 1.4-fold increased risk of composite end point (including arrhythmias).
Speckle tracking echocardiography	Haugaa et al ⁴²	94	DCM	Global LV longitudinal strain Mechanical dispersion	Each 1% worsening in global LV longitudinal strain was independently associated with ventricular arrhythmias, SCD and appropriate ICD therapy (HR 1.26, 95% CI 1.03-1.54; p=0.02). Each 10 ms increment in mechanical dispersion was associated with a 1.20 increased risk for ventricular arrhythmias, SCD and appropriate ICD therapy (95% CI 1.03-1.4; p=0.02).

Abbreviations: ARVC: arrhythmogenic right ventricular cardiomyopathy; DCM: dilated cardiomyopathy; CI: confidence interval; CMR: cardiac magnetic resonance; HCM: hypertrophic cardiomyopathy; HR: hazard ratio; LGE: late gadolinium enhancement; LV: left ventricular; NA: not available; SCD: sudden cardiac death.

Figure 1. Cardiac magnetic resonance and echocardiographic speckle tracking analysis for risk stratification of patients with ischemic heart disease. Panels A and B show transmural myocardial scar in the apical septal and anteroseptal segments (arrows) and subendocardial scar in the mid inferoseptal segment. On 2-dimensional speckle tracking echocardiography, the magnitude of global longitudinal strain is -10.6% (panel C). The LV apical segments show positive values and are color-coded in blue indicating lengthening (correlating with the area of transmural scar). Panel D shows significant mechanical dispersion (65.7 ms) based on the standard deviation of time to peak longitudinal strain of 17 segments. The most delayed areas coincide with the areas with scar and impaired longitudinal strain.

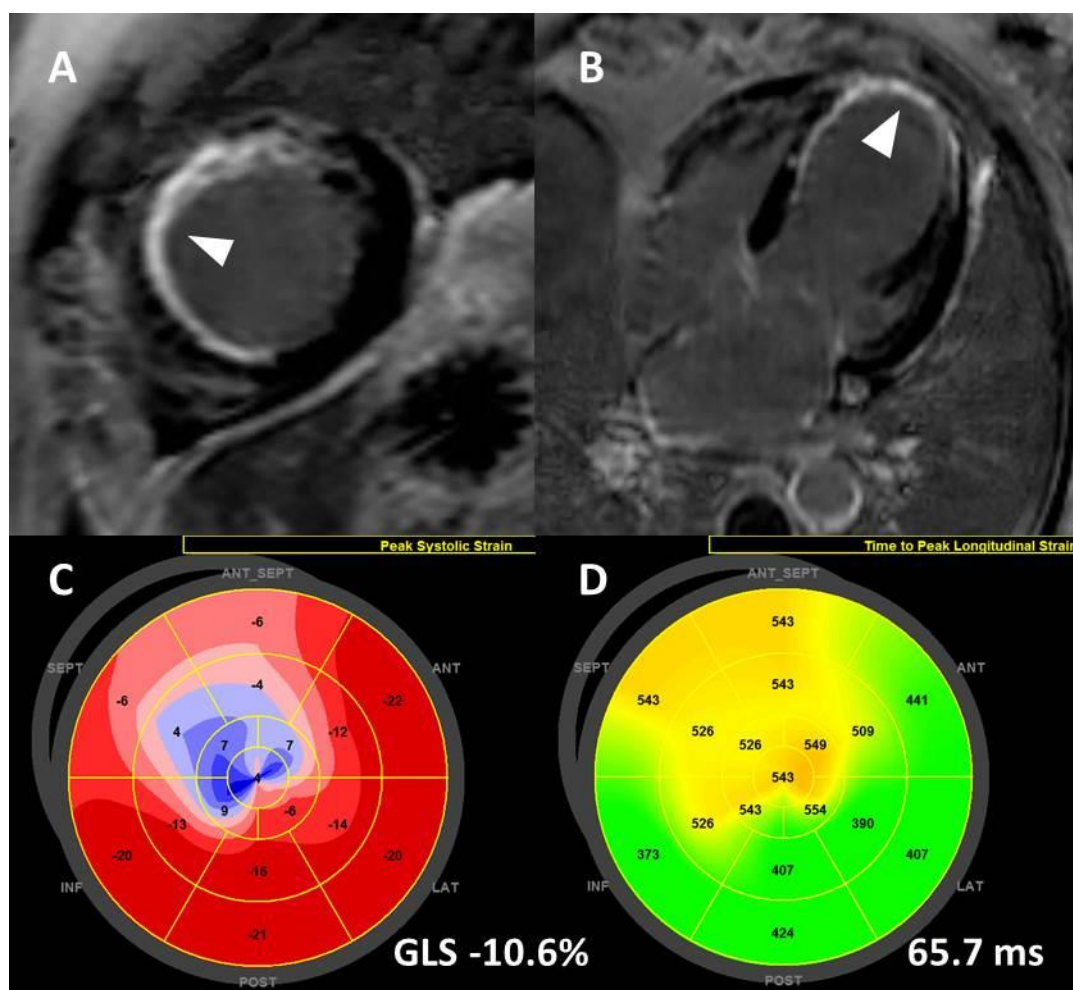

Figure 2. Patterns of late gadolinium contrast enhancement in non-ischemic

cardiomyopathies. Septal mid-wall late gadolinium enhancement (arrow) is typically observed in dilated cardiomyopathy (A). Mid-wall late gadolinium enhancement of the basal inferolateral wall (arrow) in a patient with cardiac sarcoidosis (B). Patchy mid-wall late gadolinium enhancement of the hypertrophic septum at the level of the right ventricular junction (arrow) is typical of hypertrophic cardiomyopathy (C). In cardiac amyloidosis (D), the pattern of late gadolinium enhancement is characterized by circumferential subendocardial distribution (arrows).

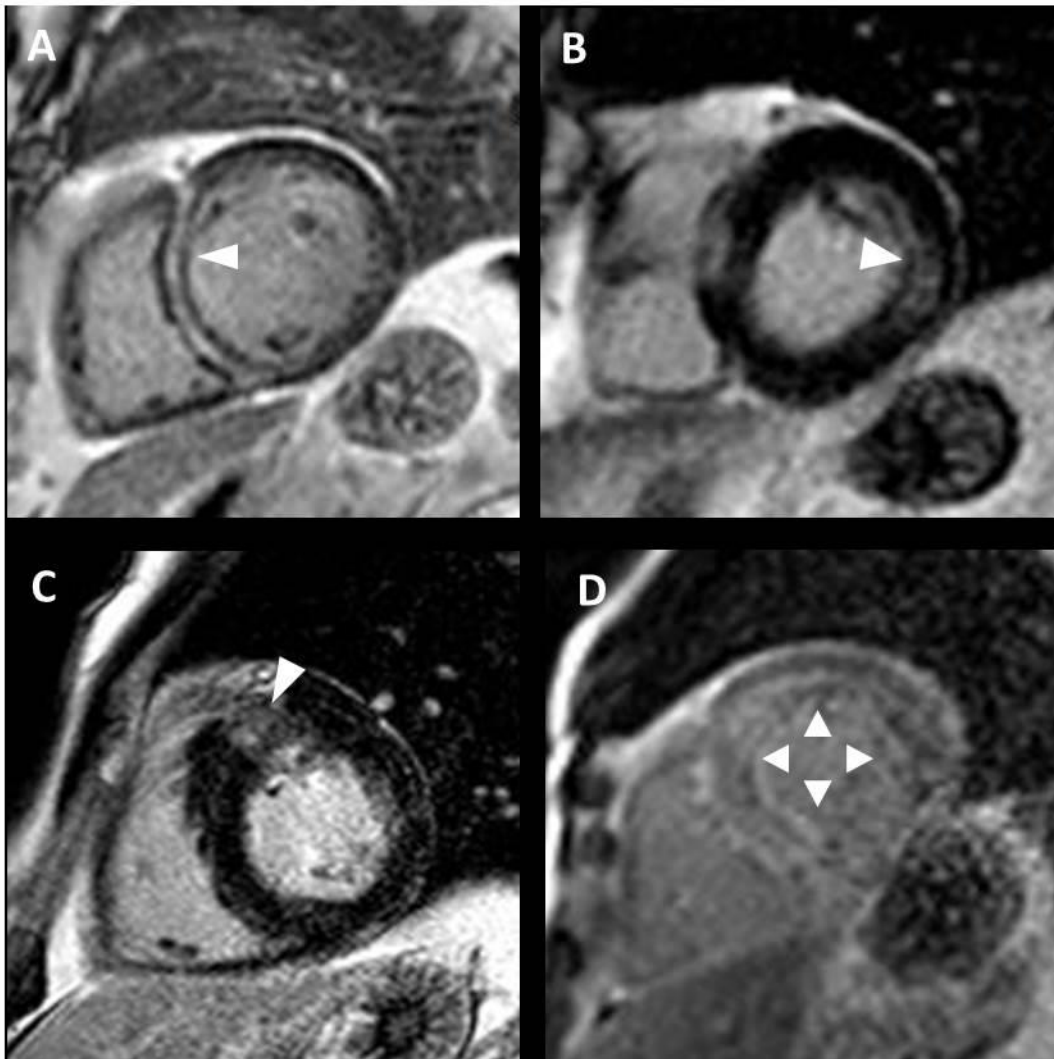

Figure 3. Hypertrophic cardiomyopathy. Panel A shows left ventricular (LV) hypertrophy with >15 mm thickness of the septal and lateral walls. Panel B shows late gadolinium enhanced cardiac magnetic resonance of a patient with hypertrophic cardiomyopathy and delayed enhancement in the septum, at the insertion of the right ventricle (arrow).

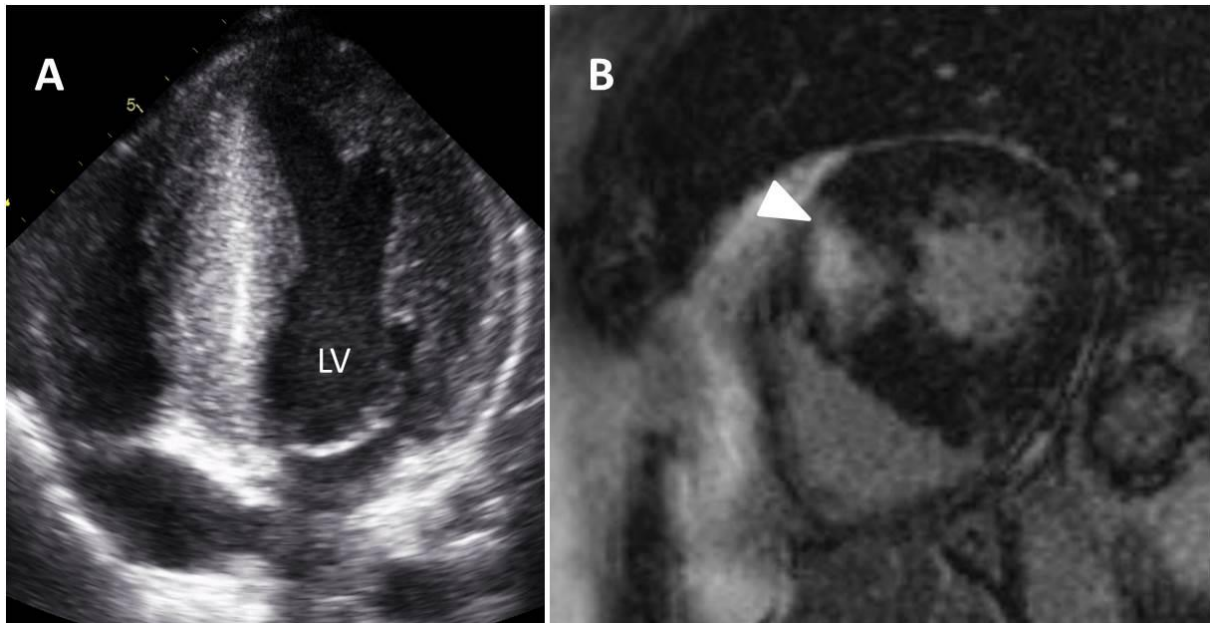

Figure 4. Risk stratification of patients with hypertrophic cardiomyopathy using two-dimensional speckle tracking echocardiography. Example of a patient with hypertrophic obstructive cardiomyopathy with asymmetric septal hypertrophy and systolic anterior motion of the mitral valve (A). On echocardiographic speckle tracking analysis, the magnitude of global left ventricular longitudinal strain (GLS) is -13.8% (B). The study by Debonnaire et al showed that patients with a left ventricular GLS \geq -14% had higher rates of appropriate implantable cardioverter defibrillator (ICD) therapy compared with patients with more preserved GLS ($<$ -14%) (C). Reproduced with permission from Debonnaire et al.⁶¹

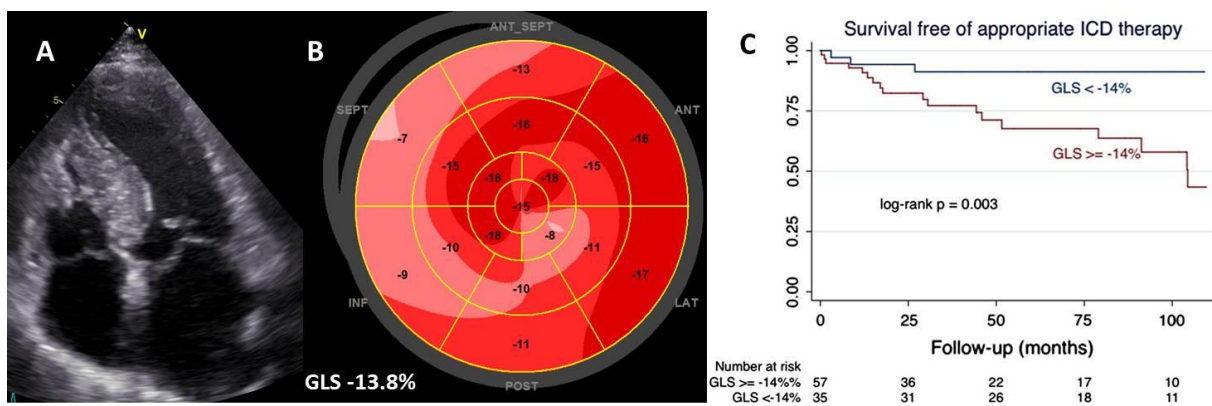

Figure 5. Cardiac magnetic resonance in arrhythmogenic right ventricular cardiomyopathy.

Example of a patient who presented with ventricular tachycardia. On cine cardiac magnetic resonance, the 4-chamber view shows a dilated right ventricle, with depressed ejection fraction (35%) and areas of dyskinesia (arrow, A). On late gadolinium contrast enhanced cardiac magnetic resonance, the areas with dyskinesia show hyperenhancement (arrow, B).

