



Alston, C. L., Howard, C., Oláhová, M., Hardy, S. A., He, L., Murray, P. G., O'Sullivan, S., Doherty, G., Hamilton-Shield, J. P., Hargreaves, I. P., Monavari, A. A., Knerr, I., McCarthy, P. W., Morris, A. A. M., Thorburn, D. R., Prokisch, H., Clayton, P., McFarland, R., Hughes, J., ... Taylor, R. W. (2016). A recurrent mitochondrial p.Trp22Arg *NDUFB3* variant causes a distinctive facial appearance, short stature and a mild biochemical and clinical phenotype. *Journal of Medical Genetics*, 53(9), 634-641. <https://doi.org/10.1136/jmedgenet-2015-103576>

Publisher's PDF, also known as Version of record

License (if available):
CC BY

Link to published version (if available):
[10.1136/jmedgenet-2015-103576](https://doi.org/10.1136/jmedgenet-2015-103576)

[Link to publication record in Explore Bristol Research](#)
PDF-document

This is the final published version of the article (version of record). It first appeared online via BMJ Publishing Group at <http://img.bmj.com/content/53/9/634>. Please refer to any applicable terms of use of the publisher.

University of Bristol - Explore Bristol Research

General rights

This document is made available in accordance with publisher policies. Please cite only the published version using the reference above. Full terms of use are available:
<http://www.bristol.ac.uk/red/research-policy/pure/user-guides/ebr-terms/>



OPEN ACCESS

SHORT REPORT

A recurrent mitochondrial p.Trp22Arg *NDUFB3* variant causes a distinctive facial appearance, short stature and a mild biochemical and clinical phenotype

Charlotte L Alston,¹ Caoimhe Howard,² Monika Oláhová,¹ Steven A Hardy,¹ Langping He,¹ Philip G Murray,³ Siobhan O'Sullivan,⁴ Gary Doherty,⁴ Julian P H Shield,⁵ Iain P Hargreaves,⁶ Ardesir A Monavari,² Ina Knerr,² Peter McCarthy,² Andrew A M Morris,⁷ David R Thorburn,⁸ Holger Prokisch,⁹ Peter E Clayton,³ Robert McFarland,¹ Joanne Hughes,² Ellen Crushell,² Robert W Taylor¹

► Additional material is published online only. To view please visit the journal online (<http://dx.doi.org/10.1136/jmedgenet-2015-103576>).

For numbered affiliations see end of article.

Correspondence to

Professor Robert W Taylor, Wellcome Trust Centre for Mitochondrial Research, Institute of Neuroscience, The Medical School, Newcastle upon Tyne NE2 4HH, UK; robert.taylor@ncl.ac.uk

Received 12 November 2015

Revised 16 March 2016

Accepted 27 March 2016

Published Online First

18 April 2016

ABSTRACT

Background Isolated Complex I deficiency is the most common paediatric mitochondrial disease presentation, associated with poor prognosis and high mortality. Complex I comprises 44 structural subunits with at least 10 ancillary proteins; mutations in 29 of these have so far been associated with mitochondrial disease but there are limited genotype-phenotype correlations to guide clinicians to the correct genetic diagnosis.

Methods Patients were analysed by whole-exome sequencing, targeted capture or candidate gene sequencing. Clinical phenotyping of affected individuals was performed.

Results We identified a cohort of 10 patients from 8 families (7 families are of unrelated Irish ancestry) all of whom have short stature (<9th centile) and similar facial features including a prominent forehead, smooth philtrum and deep-set eyes associated with a recurrent homozygous c.64T>C, p.Trp22Arg *NDUFB3* variant. Two sibs presented with primary short stature without obvious metabolic dysfunction. Analysis of skeletal muscle from three patients confirmed a defect in Complex I assembly.

Conclusions Our report highlights that the long-term prognosis related to the p.Trp22Arg *NDUFB3* mutation can be good, even for some patients presenting in acute metabolic crisis with evidence of an isolated Complex I deficiency in muscle. Recognition of the distinctive facial features—particularly when associated with markers of mitochondrial dysfunction and/or Irish ancestry—should suggest screening for the p.Trp22Arg *NDUFB3* mutation to establish a genetic diagnosis, circumventing the requirement of muscle biopsy to direct genetic investigations.

may present with disease affecting a single organ or have a multisystemic disorder typical of conditions such as Leigh syndrome. Approximately 70% of paediatric mitochondrial disease cases are caused by nuclear gene variants, while ~30% harbour defects involving mitochondrially encoded (mtDNA) genes.^{2 3} Conversely, mtDNA mutations more often underlie adult mitochondrial disease presentations.⁴ Beyond these prevalence statistics, the clinical and genetic heterogeneity results in a complex diagnostic pathway that usually relies on biochemical analysis of a muscle biopsy to direct genetic testing. Sanger sequencing of genes selected and prioritised according to clinical phenotype and biochemical results, as well as tissue biopsies, are being replaced by next-generation sequencing (NGS) strategies including candidate gene panels⁵ and whole-exome sequencing.^{6 7}

Investigation of isolated Complex I deficiency is particularly amenable to an NGS-based strategy given the number of genes implicated in its pathogenesis, with 44 structural subunits and at least 10 ancillary proteins required for enzyme assembly. It is the most common paediatric mitochondrial respiratory chain deficiency and mutations have been described in at least 29 genes to date,⁸ almost all being associated with a poor clinical course and bleak prognosis.⁸ Here we report the clinical and molecular genetic investigation of 10 patients from 8 unrelated families who all harbour an identical homozygous c.64T>C, p.Trp22Arg *NDUFB3* mutation, affecting a Complex I accessory subunit, previously reported in association with severe neurological presentations.^{9 10} Most of our patients had considerably milder presentations despite harbouring the same variant. Recognition of mild dysmorphic facial features common to our initial patients prompted screening for the p.Trp22Arg *NDUFB3* variant in similar patients, leading to five further genetic diagnoses. This report demonstrates that the c.64T>C, p.Trp22Arg *NDUFB3* mutation can be associated with good long-term prognosis and that recognition of a cluster of physical



CrossMark

To cite: Alston CL, Howard C, Oláhová M, et al. *J Med Genet* 2016;**53**:634–641.

INTRODUCTION

Mitochondrial respiratory chain disease is a significant cause of human disease with a population prevalence of approximately 1 in 5000 in adults and children.¹ Symptoms can manifest in the neonatal period but onset is often later in infancy, early childhood or even delayed to adulthood. Patients

characteristics may enable rapid diagnosis of *NDUFB3*-related mitochondrial disease, circumventing invasive procedures or extensive genetic testing.

SUBJECTS AND METHODS

All patient samples were referred to the nationally commissioned 'Highly Specialised Mitochondrial Diagnostic Laboratory' in Newcastle upon Tyne for investigation of a putative mitochondrial defect. A clinical summary for each patient is given in [table 1](#); detailed case reports are provided as online supplementary information. Informed parental consent was obtained.

Histochemical and biochemical analyses

Enzymatic activities of individual mitochondrial respiratory chain complexes were determined in patient muscle biopsies as previously described.¹¹

Targeted next-generation sequencing

A custom 84.38 Kb Ampliseq panel was designed using the Ion Ampliseq Designer V2.2.1 (<http://www.ampliseq.com>) to target 49 genes implicated in Complex I deficiency (see online supplementary table S1). To generate the barcoded Ampliseq target library using the Ion AmpliSeq Library Kit 2.0 and Ion Xpress Barcode Adapter 1–96 Kit, 40 ng patient DNA was used. Libraries were quantified using an Agilent 2100 Bioanalyser and pooled at 100 pM for emulsion PCR and enrichment using the Ion OneTouch2 and Enrichment system. Sequencing using the Ion PGM 200 Sequencing Kit was performed using 316 chips on an Ion PGM Sequencer, all according to the manufacturer's protocol. Torrent Suite V4.2.1 was used to align reads against the human genome (hg19). The Variant Caller plugin was used to identify sequence variants that were annotated using wANNOVAR.¹²

Whole-exome sequencing

Targeted enrichment and sequencing was performed using 3 µg patient DNA. Enrichment was performed using the Illumina HiSeq Sure Select All Exon v5 Enrichment Kit, and sequencing was performed on an Illumina HiSeq 2500 sequencer, all as directed. Sequence data were mapped with BWA software to the human genome (hg19). Variants were called using GATK V2.4.7 software and annotated using Ensembl V.72. Ensembl's 'defined consequence hierarchically' system retained the highest impacting gene variant. Filtering removed variants with $\leq 5\times$ coverage, a minor allele frequency (MAF) >1%, those predicted to be non-functional, and those reported in dbSNP138 (unless seen in the Human Gene Mutation Database (HGMD)) or an in-house database (n=647 exomes).

Mutation screening, confirmation and carrier testing

The c.64T>C, p.Trp22Arg *NDUFB3* sequence variant was screened and confirmed using M13-tagged amplicons and Sanger sequencing with BigDye V3.1 kit (Life Technologies). Capillary electrophoresis was performed using an ABI3130xl. Familial screening for the c.64T>C, p.Trp22Arg *NDUFB3* sequence variant was undertaken using parental and sibling DNA samples where available and appropriate.

Haplotype analysis

A putative founder effect was investigated by genotyping two proximal (D2S309 and D2S2214) and two distal (D2S116 and D2S2309), short tandem repeat (STR) markers flanking the *NDUFB3* gene. Corresponding PCR primers are listed on Ensembl. Mapping distance was calculated using MAP-O-MAT.¹³

Western blotting and blue native polyacrylamide gel electrophoresis

Mitochondrial fractions from control and patient muscle were prepared for western blotting and blue native polyacrylamide gel electrophoresis (BN-PAGE) as described previously.¹⁴ Protein concentrations were determined with the Pierce bicinchoninic acid (BCA) Protein Assay Kit. Muscle protein extracts (100 µg) were loaded on Native PAGE 4–16% BisTris gels, electrophoretically separated in the first dimension before proteins were immobilised onto a polyvinylidene fluoride (PVDF) membrane (Immobilon-P, Millipore Corporation) and subjected to standard immunoblotting analysis of oxidative phosphorylation (OXPHOS) complexes using primary and horseradish peroxidase conjugated secondary antibodies as described.¹⁴ For western blotting, equal amounts of muscle protein (50 µg) were loaded on 12% gels and resolved by sodium dodecyl sulfate-polyacrylamide gel electrophoresis (SDS-PAGE), followed by wet transfer to PVDF membrane and subsequent immunodetection.

RESULTS

Clinical findings

We describe five female and five male paediatric patients, each of whom are of short stature and share characteristic facial features. All weighed less than the 9th centile at birth, 8/10 were below the 2nd centile (80%). Clinical photography illustrates the prominent forehead, poorly defined philtrum and deep-set eyes ([figure 1A, B](#)). The majority of patients presented following a life-threatening metabolic crisis early in life followed by a period of sustained improvement. Subsequently, their clinical course has been largely benign but for occasional bouts of lactic acidosis associated with minor illnesses. A previous female sibling to patients 6 and 7 was born at term with growth restriction, became unwell and died on day 2 of life with profound lactic acidosis and multiorgan failure (no DNA was available for analysis). Patients 8 and 9 (siblings) presented to endocrinology for investigation of primary growth failure and were initially suspected to have 3M syndrome. Poor linear growth was seen in all patients, three patients have had growth hormone treatment with variable response.

Histochemical and biochemical analyses of mitochondrial respiratory chain enzymes

Where muscle biopsy had been performed, we identified an isolated Complex I deficiency ([table 1](#)). No muscle biopsy was available for patients 8 and 9 as a metabolic condition was not suspected.

Identification of a common underlying genetic defect

All patients in the cohort were found to harbour an identical homozygous c.64T>C, p.Trp22Arg *NDUFB3* sequence variant ([table 1](#)). Each of the three patients analysed by targeted NGS harboured between 54 and 57 genomic variants which were filtered to exclude those with a MAF >1% and variants outside the coding region ± 10 bp of the intron/exon boundaries. For cases identified by whole exome sequencing (WES), from the 526 candidate variants compatible with autosomal recessive inheritance only a single, homozygous variant in *NDUFB3*, c.64T>C, p.Trp22Arg remained after filtering. All NGS-based strategies were confirmed by conventional Sanger sequencing.

The c.64T>C (chr2(hg38):g.201078946T>C) variant is referenced on dbSNP (rs142609245) and variant frequencies are recorded on ESP6500 (European: 14/8586 alleles (0.16%);

Table 1 Clinical and biochemical findings in the patient cohort

Patient (sex)	Ancestry	Clinical Presentation	Gestational age and birth weight (centile)	Age at latest review	Height at review (centile)	Lactate	Physical appearance			Residual CI activity*	Identified by
							Short stature	Prominent forehead	Long/thin philtrum		
1 (M)	English	RSV+ acute respiratory collapse and hypoglycaemia aged 8 weeks requiring intubation for 8 days. Pulmonary hypertension on echocardiogram. Maximum-recorded lactate 14 mmol/L. Discharged after 18 days. Normal cardiac function and morphology at 13 months.	Term <0.4th	9.5 years	<0.4th	+++	+	+	+	35%	Targeted NGS panel.
2 (F)	Irish	IUGR. Acute life-threatening event, age 20 days, required intubation. Hypertrophic cardiomyopathy.	30weeks 2nd	6 years	2nd	+	+	+	+	33%	Targeted NGS panel.
3 (F)	Irish	IUGR and oligohydramnios, FTT, mild hypertrophic cardiomyopathy.	34weeks 2nd–9th	3.5 years	0.4th–2nd	++	+	+	+	32%	Targeted NGS panel.
4 (F)	Irish	Growth restriction. Ketotic hypoglycaemia following vomiting illness. Short stature prompted endocrinology referral. Growth hormone therapy. MRI: high signal in periventricular white matter and dentate nuclei.	39weeks 0.4th–2nd	8 years	n.d.	++	+	+	+	24%	Mutation screen.
5 (M)	Irish	IUGR. Poor feeding. Congenital hypothyroidism (strong paternal family history). Developmental delay, growth failure, FTT, learning difficulties. Endocrinology review for short stature.	37weeks 0.4th–2nd	10 years	0.4th	+	+	+	+	35%	Mutation screen.
6 (F)	Irish	Oligohydramnios. IUGR. Poor feeding at birth. MRI brain and echocardiogram normal. Age-appropriate skills. Family history of previous neonatal death.	37weeks <0.4th	2.5 years	2nd–9th	+++	+	+	+	35%	Mutation screen.
7 (M)	Irish	Sib of P6. IUGR. Normal echocardiogram and cranial ultrasound. Normal development.	36weeks 2nd–9th	10 months	9th	++	+	+	+	n.d.	Mutation screen.
8 (M)	Irish	Initial poor feeding. Short stature prompted endocrinology review. Growth hormone therapy. MRI: high signal in globus pallidus. Echo: murmur. ECG: Wolff–Parkinson–White syndrome.	Term 0.4th–2nd	9.5 years	2nd	–	+	+	+	n.d.	Whole-exome sequencing; endocrinology.
9 (F)	Irish	Sib of P8. IUGR. Growth hormone therapy. Normal MRI brain, echocardiogram and ECG.	Term <0.4th	8 years	2nd	–	+	+	+	n.d.	Whole-exome sequencing; endocrinology.
10 (M)	Irish	IUGR, chronic lung disease, growth restriction and weight faltering. Dysmorphic with partial agenesis of corpus callosum. Acute collapse with rhinovirus bronchiolitis, severe pulmonary hypertension at 5.5 months. Elevated lactates with intercurrent illnesses.	31weeks <0.4th	11 months	<0.4th	+++	+	+	+	36%	Mutation screen.

*Residual Complex I activities, normalised to the activity of the matrix marker enzyme citrate synthase, are expressed as a percentage of mean control values. FTT, failure to thrive; IUGR, intrauterine growth restriction; N.D., not determined; NGS, next-generation sequencing; RSV, respiratory syncytial virus.

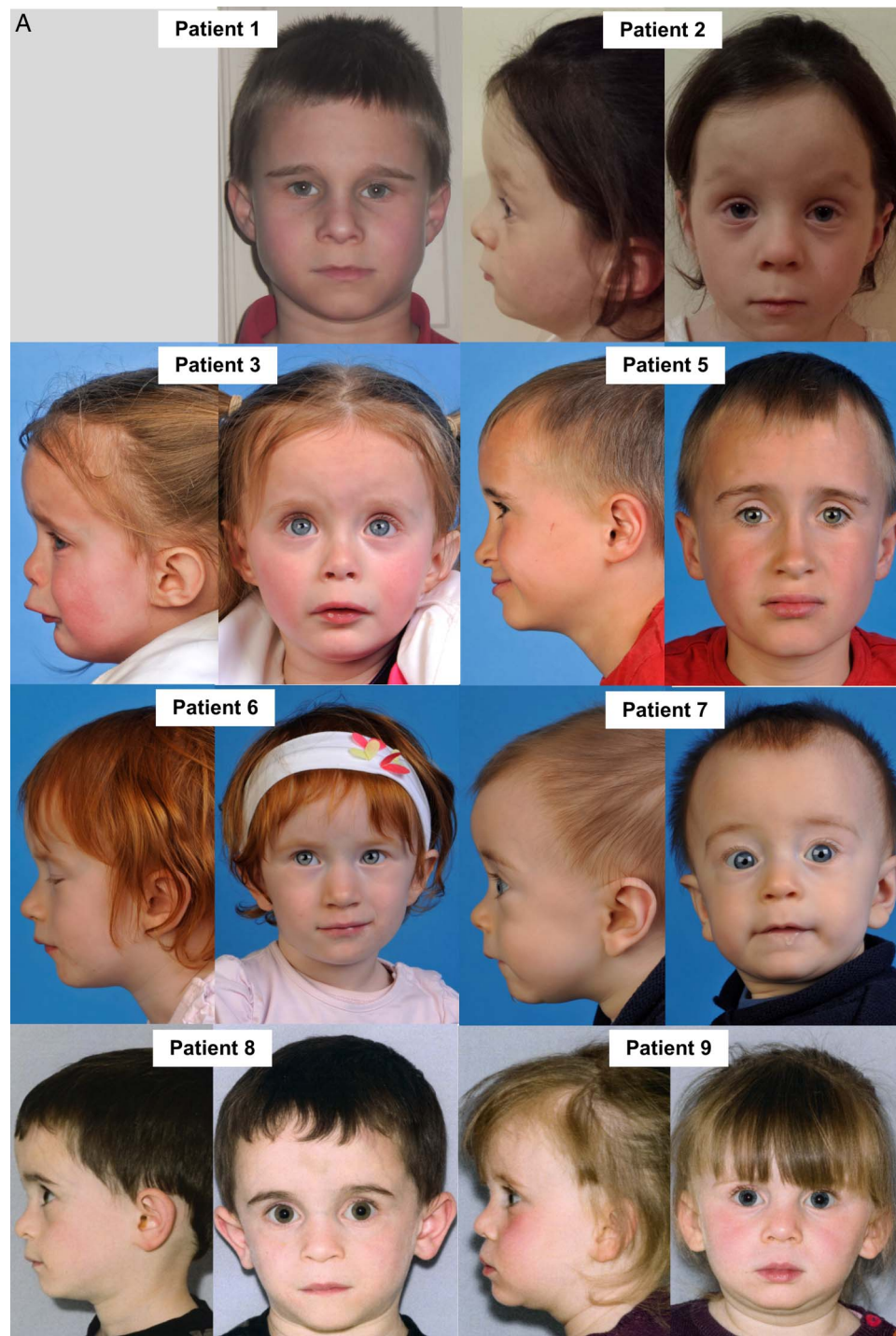

Figure 1 Clinical presentation associated with homozygous *NDUFB3* variant (A) Clinical photographs of eight patients harbouring a homozygous pathogenic c.64T>C, p.Trp22Arg *NDUFB3* variant. Patient 1 is of English descent, whereas the remaining cases are all of Irish heritage. Patients 6/7 and 8/9 are clinically affected sibling pairs. All have characteristic physical features including a prominent forehead, smooth philtrum, deep-set eyes and low-set ears. (B) Clinical photographs of patient 10, the youngest case within our cohort, illustrating the characteristic physical features associated with the p.Trp22Arg *NDUFB3* variant.

African-American: 2/4404 alleles (0.05%)) and ExAC (Non-Finnish Europeans: 69/66 604 alleles (0.1%); African: 2/10 390 alleles (0.02%); Latino: 1/11 568 alleles (0.01%); South Asian: 9/16 484 alleles (0.05%)). There are no homozygous cases recorded on either ESP6500¹⁵ or ExAC¹⁶ databases. Although the highest prevalence is recorded in European populations, the presence of the c.64T>C, p.Trp22Arg *NDUFB3*

variant in non-European populations suggests other independent occurrences of this pathogenic mutation.

Carrier testing

With the exception of patients 4 and 5, where familial samples were unavailable, parental carrier testing confirmed recessive inheritance. Analysis of samples from the unaffected twin of

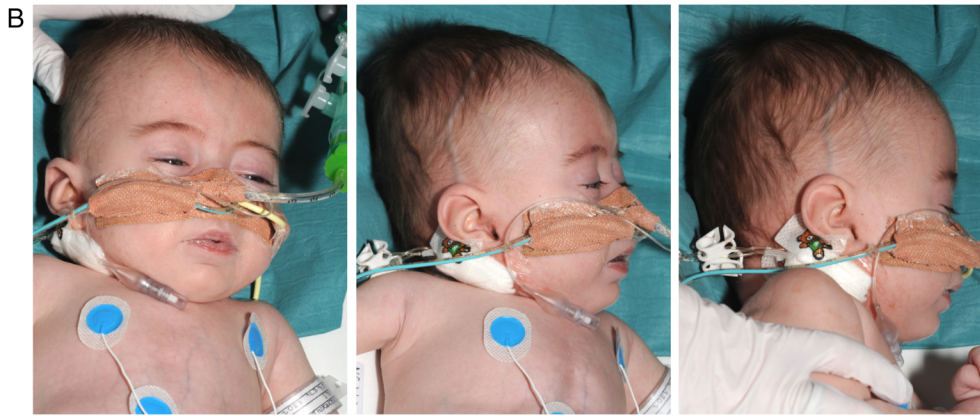

Figure 1 Continued

patient 1 and the three unaffected siblings of patients 8 and 9 confirmed the homozygous genotype segregates with a clinically affected status.

Haplotype analysis

Analysis of the *NDUFB3*-flanking STR markers across 0.5cM support multiple, independent occurrences of the c.64T>C, p.Trp22Arg variant (see online supplementary figure). Analysis of the markers most proximal to the *NDUFB3* gene (D2S309 and D2S2309), those most likely to be in linkage disequilibrium, shows three discrete haplotypes (1-1, 2-1 and 1-2). When including the distal STR markers in the analysis, this increases to seven haplotypes (*a-f*, plus #). There is one particularly prevalent haplotype ('*a*') in the patient cohort that is present in the heterozygous state in 8/10 cases and homozygous for 1/10 cases, supporting a founder allele. Additionally, the '*b*' and '*c*' haplotypes are present in two unrelated families. Haplotype analysis of the two previously reported cases shows the variants are also on the background of either the '*a*' or '*b*' haplotypes, suggesting a shared founder. We infer that the '#' haplotype corresponds to the allele harbouring the truncating *NDUFB3* mutation reported by Haack *et al*, as patient RC1 harboured a p.Trp22Arg variant in compound heterozygosity with p.Gly70*.

Steady-state levels of respiratory chain components and complexes

The p.Trp22Arg variant affects an evolutionary conserved amino acid residue (figure 2A). We investigated the steady-state protein levels of OXPHOS subunits in muscle available from three patients harbouring a homozygous p.Trp22Arg *NDUFB3* variant by SDS-PAGE and immunoblotting. The steady-state levels of Complex I subunit proteins *NDUFB8* and *NDUFA9* were decreased in all three patients while levels of protein components of Complexes II, III, IV and V were normal (figure 2B). Analysis of the assembly of OXPHOS complex subunits into mitochondrial respiratory chain complexes was undertaken by BN-PAGE, showing a decrease of fully assembled Complex I in P6, P2 and P3 muscle—correlating with the recorded biochemical defect—while the assembly profile of Complexes II, III, IV and V were all normal (figure 2C). Immunoblotting with *NDUFB8* appeared to show partially assembled Complex I intermediates of ~650 kDa in patient muscle, consistent with other defects involving subcomplex I β of the hydrophobic membrane arm, of which *NDUFB3* and *NDUFB8* are both integral components.^{17–19}

DISCUSSION

Mitochondrial disease presentations are frequently heterogeneous, with a paucity of genotype-phenotype correlations to direct molecular genetic testing even with a known biochemical diagnosis. We present a cohort of 10 patients from 8 non-consanguineous families who harbour a homozygous c.64T>C, p.Trp22Arg *NDUFB3* variant; together these patients represent a distinct clinical presentation. The majority of patients presented with intrauterine growth restriction (IUGR) and share characteristic facial features including a prominent forehead, smooth philtrum, deep-set eyes and low-set ears. All patients are short (height <9th centile) and while short stature is not uncommon in mitochondrial disorders, dysmorphic features are rare with the exception of *PUS1*²⁰ and *FBXL4*²¹ mutations. *NDUFB3* encodes a structural Complex I subunit, and contrary to reported Complex I-deficient cases there were surprisingly few persistent features of mitochondrial disease; blood lactate levels were typically normal, although transient acidotic events were reported following illness leading, in some cases, to hospital admission before recovery. There were no seizures, ataxia or other neurological deficit noted; patients 2 and 3 had hypertrophic cardiomyopathy on echocardiography, but this resolved with time. All patients are reported to be well, with good levels of energy, attaining developmental milestones and making good progress at school (where appropriate). Patient 10 (<1 year of age) is much younger than the rest of our patient cohort, but is making excellent developmental progress (see online supplementary case reports).

With the exception of one patient (patient 1), all are reported to be of Irish ancestry. Interestingly, analysis of the *NDUFB3*-flanking STR markers supports multiple, independent occurrences of the c.64T>C, p.Trp22Arg variant, despite its prevalence in the Irish population. Across the 0.5cM region analysed, there are six different p.Trp22Arg alleles; given that this region is not a recognised recombination hot spot, it is likely that the mutation has arisen independently and recurrently although our data suggest a common founder for some cases and cannot fully exclude recombination as a contributory factor.

The c.64T>C, p.Trp22Arg *NDUFB3* variant is represented on the ExAC server (0/81/121214 (homozygous/heterozygous/alleles); MAF=6.6 $\times 10^{-4}$) and has been reported in the literature twice previously, once in compound with a nonsense mutation and once as a homozygote; functional complementation experiments confirmed *NDUFB3* as the causative gene defect in both cases.^{9 10} The homozygous case reported by Calvo *et al*⁹ had IUGR (weight <3rd centile) and presented with hypotonia

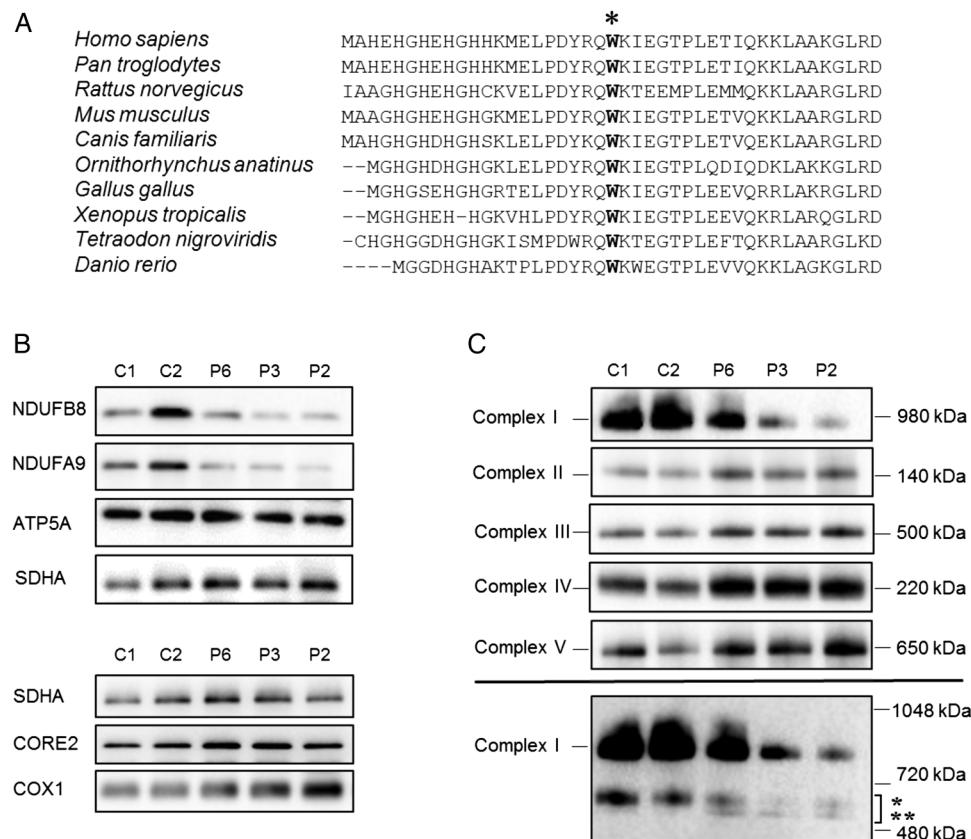

Figure 2 Analysis of OXPHOS complex assembly and protein expression levels (A) Clustal Omega sequence alignment shows the evolutionary conservation of the p.Trp22 residue (marked with asterix), based on the human sequence (amino acids 1–43). (B) Immunoblot analysis of steady state levels of OXPHOS subunits in mitochondrial lysates isolated from control (C1, C2) and patient skeletal muscle samples (P6, P3, P2). OXPHOS subunit-specific antibodies against the indicated proteins showed a marked decrease in Complex I subunits (NDUFB8 and NDUFA9) in patient samples compared with controls. (C) One-dimensional blue native polyacrylamide gel electrophoresis (PAGE) (4–16% gradient) analysis showing a defect in the assembly of Complex I in patients with the homozygous *NDUFB3* variant. Individual OXPHOS complexes were detected by immunoblotting using subunit-specific antibodies (Complex I (NDUFB8), Complex II (SDHA), Complex III (UQCRC2), Complex IV (COX1) and Complex V (ATP5A)). The assembly of Complexes II–V was normal in all three patient samples when compared with age-matched controls. The lower panel suggests a presence of additional, partially assembled Complex I intermediates in both control and patient samples; the upper band (indicated by *) is likely to represent the ~650 kDa β subcomplex of the hydrophobic membrane arm while the lower band (indicated by **) represents partially assembled intermediates which are only visible in patient samples. These were detected by probing with an antibody raised against NDUFB8 and are in agreement with published studies.¹⁷ In (B) and (C), SDHA (Complex II) was used as loading control.

and lactic acidosis, required ventilation and died at 4 months of age. The other reported case was born at 35 weeks gestation with low birth weight (3rd centile), with severe lactic acidosis and ketosis developing by day 2. Despite an initially severe presentation, her symptoms ameliorated and she is reported to remain of short stature but suffers illness-induced bouts of lactic acidosis. An older sibling of patients 6 and 7 in our series died on day 2 of life with profound lactic acidosis and multiorgan failure. No underlying cause was identified but a metabolic disorder was suspected, prompting early metabolic investigation of subsequent siblings.

Functional investigation of available patient muscle biopsy revealed a marked decrease in steady state levels of Complex I structural subunits, and although BN-PAGE analysis showed fully assembled Complex I to be diminished, some fully assembled Complex I remains. This is in stark contrast to many Complex I structural subunit defects, where levels of fully assembled Complex I are often entirely depleted,²² and could provide an explanation for the milder clinical phenotypes observed in our patient cohort. Nuclear modifiers or mtDNA background could influence the prognosis but therapeutic intervention (see online supplementary case reports) and effective

life support measures are most likely to contribute to the survival rate in our patients who presented in acute metabolic crisis. Evidence of mitochondrial proliferation was present in available muscle biopsy samples with elevated citrate synthase activity and ragged-red fibres indicating a cellular response to metabolic dysfunction. Our cohort and previously reported cases demonstrate this is a successful strategy for some but not all. Typically, paediatric mitochondrial disease patients progressively decline, with the exception of some patients with *TRMU* mutations or the m.14674T>C/G mt-tRNA^{Glu} ‘reversible cytochrome c oxidase (COX) deficiency’ variants. We show that the p.Trp22Arg *NDUFB3* mutation can also be associated with good long-term survival, even when some patients present in acute metabolic crisis with an isolated Complex I deficiency in muscle.

Another unique aspect of this case series involves patients 8 and 9; all other cases were referred by metabolic paediatricians but these children were diagnosed by paediatric endocrinologists investigating primary short stature. Blood lactates were normal for both children but patient 9 presented with Kussmaul-type respiration aged 2 years, which could be consistent with lactic acidosis. In light of the reported c.64T>C, p.Trp22Arg *NDUFB3* cases, cardiac

Genotype-phenotype correlations

screening was performed, revealing Wolff–Parkinson–White (WPW) syndrome in patient 8, a rare cardiac conduction defect which is over-represented in patients with mitochondrial disease.²³ The initial manifestation of WPW syndrome can be sudden death and the diagnosis might facilitate interventions including non-invasive risk stratification and/or therapeutic ablation.²⁴

Many cases of isolated Complex I deficiency associated with nuclear gene mutations are discrete entities and no common variant accounts for more than a few apparently unrelated cases.²⁵ We present 10 patients from 8 families who harbour the same homozygous *NDUFB3* variant and share a plethora of unifying physical features, an unprecedented finding in association with isolated Complex I deficiency. Recognition of the distinctive facial features in combination with short stature should suggest screening for the c.64T>C, p.Trp22Arg *NDUFB3* mutation, even in the absence of ‘classic’ metabolic symptoms, and particularly when Irish ancestry is involved.

Author affiliations

¹Wellcome Trust Centre for Mitochondrial Research, Institute of Neuroscience, Newcastle University, Newcastle upon Tyne, UK

²National Centre for Inherited Metabolic Disorders, Temple Street Children’s University Hospital, Dublin, Ireland

³Centre for Paediatrics and Child Health, Institute of Human Development, Faculty of Medical & Human Sciences, University of Manchester, & Manchester Academic Health Science Centre, Manchester, UK

⁴Department of Metabolic Paediatrics, Royal Hospital for Sick Children, Belfast, UK

⁵University of Bristol and Bristol Royal Hospital for Children, Bristol, UK

⁶Neurometabolic Unit, National Hospital for Neurology and Neurosurgery, London, UK

⁷Manchester Centre for Genomic Medicine, Central Manchester University Hospitals NHS Foundation Trust, Manchester Academic Health Science Centre, Manchester, UK

⁸Department of Paediatrics, The Royal Children’s Hospital, Murdoch Children’s Research Institute, University of Melbourne, Parkville, Australia

⁹Institute of Human Genetics, Helmholtz Zentrum München, German Research Center for Environmental Health, Munich, Germany

Acknowledgements The authors thank James O’Sullivan, Beverly Anderson and Simon Williams from the Manchester Centre for Genomic Medicine for their support.

Contributors CLA, RM, MO and RWT contributed to the project design, analysis of the data and/or the drafting of the manuscript. CH, PGM, SO’S, GD, JPHS, AAM, IK, PM, AAMM, DRT, HP, PEC, JH and EC recruited patients and family members and phenotypically characterised the families. CLA, MO, SAH, LH and IPH performed the biochemical and molecular genetic studies. All authors critically revised the manuscript text. RWT supervised the study.

Funding This work was supported by grants (to RWT and RM) from The Wellcome Trust Centre for Mitochondrial Research (0969192/11/2), the Medical Research Council (UK) Centre for Translational Muscle Disease Research (G0601943), The Lily Foundation and the UK NHS Highly Specialised Commissioners which funds the “Rare Mitochondrial Disorders of Adults and Children” Diagnostic Service in Newcastle upon Tyne (<http://www.newcastle-mitochondria.com>). HP was supported by the German Bundesministerium für Bildung und Forschung (BMBF) through the German Network for mitochondrial disorders (mitoNET, 01GM1113C) and the E-Rare project GENOMIT (01GM1207). This work was supported by an Early Career Grant from the Society for Endocrinology to PGM. CLA is the recipient of a National Institute for Health Research (NIHR) doctoral fellowship (NIHRHCS-D12-03-04).

Disclaimer The views expressed are those of the authors and not necessarily those of the NHS, the NIHR or the Department of Health.

Competing interests None declared.

Patient consent Obtained.

Ethics approval NRES Committee North East – Newcastle and North Tyneside 1.

Provenance and peer review Not commissioned; externally peer reviewed.

Open Access This is an Open Access article distributed in accordance with the terms of the Creative Commons Attribution (CC BY 4.0) license, which permits others to distribute, remix, adapt and build upon this work, for commercial use, provided the original work is properly cited. See: <http://creativecommons.org/licenses/by/4.0/>

REFERENCES

- Składal D, Halliday J, Thorburn DR. Minimum birth prevalence of mitochondrial respiratory chain disorders in children. *Brain* 2003;126(Pt 8):1905–12.

- Swalwell H, Kirby DM, Blakely EL, Mitchell A, Salemi R, Sugiana C, Compton AG, Tucker EJ, Ke BX, Lamont PJ, Turnbull DM, McFarland R, Taylor RW, Thorburn DR. Respiratory chain complex I deficiency caused by mitochondrial DNA mutations. *Eur J Hum Genet* 2011;19:769–75.
- Scaglia F, Towbin JA, Craigen WJ, Belmont JW, Smith EO, Neish SR, Ware SM, Hunter JV, Fernbach SD, Vladutiu GD, Wong LJ, Vogel H. Clinical spectrum, morbidity, and mortality in 113 pediatric patients with mitochondrial disease. *Pediatrics* 2004;114:925–31.
- Gorman GS, Schaefer AM, Ng Y, Gomez N, Blakely EL, Alston CL, Feeney C, Horvath R, Yu-Wai-Man P, Chinnery PF, Taylor RW, Turnbull DM, McFarland R. Prevalence of nuclear and mitochondrial DNA mutations related to adult mitochondrial disease. *Ann Neurol* 2015;77:753–9.
- Nishio SY, Hayashi Y, Watanabe M, Usami S. Clinical application of a custom AmpliSeq library and ion torrent PGM sequencing to comprehensive mutation screening for deafness genes. *Genet Test Mol Biomarkers* 2015;19:209–17.
- Yang Y, Muzny DM, Xia F, Niu Z, Person R, Ding Y, Ward P, Braxton A, Wang M, Buhay C, Veeraraghavan N, Hawes A, Chiang T, Leduc M, Beuten J, Zhang J, He W, Scull J, Willis A, Landsverk M, Craigen WJ, Bekheirnia MR, Stray-Pedersen A, Liu P, Wen S, Alcaraz W, Cui H, Walkiewicz M, Reid J, Bainbridge M, Patel A, Boerwinkle E, Beaudet AL, Lupski JR, Plon SE, Gibbs RA, Eng CM. Molecular findings among patients referred for clinical whole-exome sequencing. *JAMA* 2014;312:1870–9.
- Taylor RW, Pyle A, Griffin H, Blakely EL, Duff J, He L, Smertenko T, Alston CL, Neeve VC, Best A, Yarham JW, Kirschner J, Schara U, Talim B, Topaloglu H, Baric I, Holinski-Feder E, Abicht A, Czermin B, Kleinle S, Morris AA, Vassallo G, Gorman GS, Ramesh V, Turnbull DM, Santibanez-Koref M, McFarland R, Horvath R, Chinnery PF. Use of whole-exome sequencing to determine the genetic basis of multiple mitochondrial respiratory chain complex deficiencies. *JAMA* 2014;312:68–77.
- Fassone E, Rahman S. Complex I deficiency: clinical features, biochemistry and molecular genetics. *J Med Genet* 2012;49:578–90.
- Calvo SE, Compton AG, Hershman SG, Lim SC, Lieber DS, Tucker EJ, Laskowski A, Garone C, Liu S, Jaffe DB, Christodoulou J, Fletcher JM, Bruno DL, Goldblatt J, Dimauro S, Thorburn DR, Mootha VK. Molecular diagnosis of infantile mitochondrial disease with targeted next-generation sequencing. *Sci Transl Med* 2012;4:118ra10.
- Haack TB, Haberberger B, Frisch EM, Wieland T, Iuso A, Gorza M, Strecker V, Graf E, Mayr JA, Herberg U, Hennermann JB, Klopstock T, Kuhn KA, Ahting U, Sperl W, Wilichowski E, Hoffmann GF, Tesarova M, Hansikova H, Zeman J, Plecko B, Zeviani M, Wittig I, Strom TM, Schuelke M, Freisinger P, Meitinger T, Prokisch H. Molecular diagnosis in mitochondrial complex I deficiency using exome sequencing. *J Med Genet* 2012;49:277–83.
- Kirby DM, Thorburn DR, Turnbull DM, Taylor RW. Biochemical assays of respiratory chain complex activity. *Methods Cell Biol* 2007;80:93–119.
- Yang H, Wang K. Genomic variant annotation and prioritization with ANNOVAR and wANNOVAR. *Nat Protoc* 2015;10:1556–66.
- Kong X, Matise TC. MAP-O-MAT: internet-based linkage mapping. *Bioinformatics* 2005;21:557–9.
- Oláhová M, Hardy SA, Hall J, Yarham JW, Haack TB, Wilson WC, Alston CL, He L, Aznauryan E, Brown RM, Brown GK, Morris AA, Mundy H, Broomfield A, Barbosa IA, Simpson MA, Deshpande C, Moeslinger D, Koch J, Stettner GM, Bonnen PE, Prokisch H, Lightowlers RN, McFarland R, Chrzanoska-Lightowlers ZM, Taylor RW. *LRPPRC* mutations cause early-onset multisystem mitochondrial disease outside of the French-Canadian population. *Brain* 2015;138(Pt 12):3503–19.
- Exome Variant Server, NHLBI GO Exome Sequencing Project (ESP), Seattle, WA. <http://evs.gs.washington.edu/EVS/> (accessed 23 Feb 2016).
- Exome Aggregation Consortium (ExAC), Cambridge, MA. <http://exac.broadinstitute.org> (accessed 23 Feb 2016).
- Antonicka H, Ogilvie I, Taivassalo T, Anitori RP, Haller RG, Vissing J, Kennaway NG, Shoubridge EA. Identification and characterization of a common set of complex I assembly intermediates in mitochondria from patients with complex I deficiency. *J Biol Chem* 2003;278:43081–8.
- Ugalde C, Vogel R, Huijbens R, Van Den Heuvel B, Smeitink J, Nijtmans L. Human mitochondrial complex I assemblies through the combination of evolutionary conserved modules: a framework to interpret complex I deficiencies. *Hum Mol Genet* 2004;13:2461–72.
- Vogel RO, Smeitink JA, Nijtmans LG. Human mitochondrial complex I assembly: a dynamic and versatile process. *Biochim Biophys Acta* 2007;1767:1215–27.
- Zeharia A, Fischel-Ghodsian N, Casas K, Bykhovskaya Y, Tamari H, Lev D, Mimouni M, Lerman-Sagie T. Mitochondrial myopathy, sideroblastic anemia, and lactic acidosis: an autosomal recessive syndrome in Persian Jews caused by a mutation in the *PUS1* gene. *J Child Neurol* 2005;20:449–52.
- Huemer M, Karall D, Schossig A, Abdenuer JE, Al Jasmi F, Biagosch C, Distelmaier F, Freisinger P, Graham BH, Haack TB, Hauser N, Hertecant J, Ebrahimi-Fakhari D, Konstantopoulou V, Leydiker K, Lourenco CM, Scholl-Burgi

- S, Wilichowski E, Wolf NI, Wortmann SB, Taylor RW, Mayr JA, Bonnen PE, Sperl W, Prokisch H, McFarland R. Clinical, morphological, biochemical, imaging and outcome parameters in 21 individuals with mitochondrial maintenance defect related to *FBXL4* mutations. *J Inherit Metab Dis* 2015;38:905–14.
- 22 Lazarou M, McKenzie M, Ohtake A, Thorburn DR, Ryan MT. Analysis of the assembly profiles for mitochondrial- and nuclear-DNA-encoded subunits into complex I. *Mol Cell Biol* 2007;27:4228–37.
- 23 Bates MG, Bourke JP, Giordano C, d'Amati G, Turnbull DM, Taylor RW. Cardiac involvement in mitochondrial DNA disease: clinical spectrum, diagnosis, and management. *Eur Heart J* 2012;33:3023–33.
- 24 Cain N, Irving C, Webber S, Beerman L, Arora G. Natural history of Wolff-Parkinson-White syndrome diagnosed in childhood. *Am J Cardiol* 2013;112:961–5.
- 25 Pagniez-Mammeri H, Loublier S, Legrand A, Benit P, Rustin P, Slama A. Mitochondrial complex I deficiency of nuclear origin I. Structural genes. *Mol Genet Metab* 2012;105:163–72.



A recurrent mitochondrial p.Trp22Arg *NDUFB3* variant causes a distinctive facial appearance, short stature and a mild biochemical and clinical phenotype

Charlotte L Alston, Caoimhe Howard, Monika Oláhová, Steven A Hardy, Langping He, Philip G Murray, Siobhan O'Sullivan, Gary Doherty, Julian P H Shield, Iain P Hargreaves, Ardeshir A Monavari, Ina Knerr, Peter McCarthy, Andrew A M Morris, David R Thorburn, Holger Prokisch, Peter E Clayton, Robert McFarland, Joanne Hughes, Ellen Crushell and Robert W Taylor

J Med Genet 2016 53: 634-641 originally published online April 18, 2016
doi: 10.1136/jmedgenet-2015-103576

Updated information and services can be found at:
<http://jmg.bmj.com/content/53/9/634>

These include:

References

This article cites 23 articles, 12 of which you can access for free at:
<http://jmg.bmj.com/content/53/9/634#BIBL>

Open Access

This is an Open Access article distributed in accordance with the terms of the Creative Commons Attribution (CC BY 4.0) license, which permits others to distribute, remix, adapt and build upon this work, for commercial use, provided the original work is properly cited. See:
<http://creativecommons.org/licenses/by/4.0/>

Email alerting service

Receive free email alerts when new articles cite this article. Sign up in the box at the top right corner of the online article.

Topic Collections

Articles on similar topics can be found in the following collections

[Open access](#) (174)
[Epidemiology](#) (626)
[Clinical diagnostic tests](#) (355)
[Genetic screening / counselling](#) (882)
[Metabolic disorders](#) (325)
[Muscle disease](#) (146)
[Neuromuscular disease](#) (257)
[Surgery](#) (105)
[Surgical diagnostic tests](#) (105)

To request permissions go to:
<http://group.bmj.com/group/rights-licensing/permissions>

To order reprints go to:
<http://journals.bmj.com/cgi/reprintform>

To subscribe to BMJ go to:
<http://group.bmj.com/subscribe/>

Notes

To request permissions go to:
<http://group.bmj.com/group/rights-licensing/permissions>

To order reprints go to:
<http://journals.bmj.com/cgi/reprintform>

To subscribe to BMJ go to:
<http://group.bmj.com/subscribe/>