



Abraham, A. R., Nicholson, L. B., Dick, A. D., Rice, C. M., & Atan, D. (2020). Intermediate uveitis associated with multiple sclerosis – diagnosis, clinical features, pathogenic mechanisms, and recommendations for management. *Neurology, Neuroimmunology and Neuroinflammation*, 8(1), Article e909. Advance online publication. <https://doi.org/10.1212/NXI.0000000000000909>

Publisher's PDF, also known as Version of record

License (if available):
CC BY

Link to published version (if available):
[10.1212/NXI.0000000000000909](https://doi.org/10.1212/NXI.0000000000000909)

[Link to publication record on the Bristol Research Portal](#)
PDF-document

This is the final published version of the article (version of record). It first appeared online via AAN Publications at <https://doi.org/10.1212/NXI.0000000000000909> . Please refer to any applicable terms of use of the publisher.

University of Bristol – Bristol Research Portal

General rights

This document is made available in accordance with publisher policies. Please cite only the published version using the reference above. Full terms of use are available: <http://www.bristol.ac.uk/red/research-policy/pure/user-guides/brp-terms/>

Intermediate uveitis associated with MS

Diagnosis, clinical features, pathogenic mechanisms, and recommendations for management

Alan Abraham, MBChB, MRCP, Lindsay Nicholson, PhD, FRCP, Andrew Dick, MD, FMedSci, FRCOphth, Claire Rice, PhD, FRCP, and Denize Atan, PhD, MRCP, FRCOphth

Correspondence

Dr. Abraham
alan.abraham@bristol.ac.uk

Neurol Neuroimmunol Neuroinflamm 2021;8:e909. doi:10.1212/NXI.0000000000000909

Abstract

Uveitis is a major cause of visual impairment and blindness among working-age adults, accounting for 10% of legal blindness in the United States. Among people with MS, the prevalence of uveitis is 10 times higher than among the general population, and because MS and uveitis share similar genetic risk factors and immunologic effector pathways, it is not clear whether uveitis is one of the manifestations of MS or a coincident disorder. This uncertainty raises several diagnostic and management issues for clinicians who look after these patients, particularly with regard to recognizing visual symptoms resulting from demyelination, intraocular inflammation, or the visual complications of disease modifying drugs for MS, e.g., fingolimod. Likewise, management decisions regarding patients with uveitis are influenced by the risk of precipitating or exacerbating episodes of demyelination, e.g., following anti-tumor necrosis factor biologic therapy, and other neurologic complications of immunosuppressive treatments for uveitis. In this review, we explore the similarities in the pathophysiology, clinical features, and treatment of patients with uveitis and MS. Based on the latest evidence, we make a set of recommendations to help guide neurologists and ophthalmologists to best manage patients affected by both conditions.

From the Translational Health Sciences (L.N., A.D., C.R., D.A.), Bristol Medical School, University of Bristol; Bristol Eye Hospital (A.A., A.D., D.A.), University Hospitals Bristol and Weston NHS Foundation Trust, United Kingdom; UCL- Institute of Ophthalmology and NIHR Biomedical Research Centre (A.D.), Moorfields Eye Hospital and UCL-Institute of Ophthalmology; and Clinical Neurosciences (C.R.), Southmead Hospital, North Bristol NHS Trust, United Kingdom.

Go to [Neurology.org/NN](https://www.neurology.org/NN) for full disclosures. Funding information is provided at the end of the article.

The Article Processing Charge was funded by the Underwood Trust.

The views expressed are those of the authors and not necessarily those of the National Health Service, the NIHR, or the Department of Health.

This is an open access article distributed under the terms of the Creative Commons Attribution License 4.0 (CC BY), which permits unrestricted use, distribution, and reproduction in any medium, provided the original work is properly cited.

Glossary

CSCR = central serous chorioretinopathy; **EAE** = experimental autoimmune encephalitis; **EAU** = experimental autoimmune uveitis; **HLA** = human leukocyte antigen; **IU** = intermediate uveitis; **MBP** = myelin basic protein; **MMF** = mycophenolate mofetil; **OCT** = optical coherence tomography; **RRMS** = relapsing-remitting MS; **Th1** = T-helper 1; **TNF** = tumor necrosis factor.

Uveitis is a major cause of visual impairment and blindness among working-age adults, accounting for 10% of legal blindness in the United States.¹ Uveitis is traditionally defined as inflammation of the uveal tract, although inflammation is not confined to the uvea; consequently, uveitis is now defined anatomically based on the principal sites of inflammation: anterior uveitis affects the iris and ciliary body; intermediate uveitis (IU) predominantly affects the vitreous; posterior uveitis affects the retina and/or choroid; and panuveitis refers to anterior, intermediate, and posterior uveitis combined.² The incidence of uveitis varies between 17.4 and 52.4 cases per 100,000 person years, and the prevalence between 69.0 to 114.5 per 100,000 persons,³ but among patients with MS, the prevalence is 1%.⁴

MS is an inflammatory demyelinating disease of the CNS, affecting almost 2.5 million people worldwide.⁵ It is frequently associated with visual symptoms caused by demyelinating lesions of afferent and efferent visual pathways. IU is the uveitis subtype most commonly associated with MS, but because retinal neurons are normally unmyelinated, IU is not a consequence of demyelination. Yet it is still not known whether IU is one of the manifestations of MS or a coincident disorder. This raises several diagnostic and management issues for clinicians who look after patients affected by both disorders with regard to recognizing visual symptoms resulting from demyelination, intraocular inflammation, or the complications of treatment.

This review summarizes the common pathophysiology and clinical features of IU and MS to draw inferences regarding the optimal management of patients affected by both conditions.

Common pathways in the pathogenesis of MS and IU

The eye and brain are immune-privileged sites, created by tight junctions between vascular endothelial cells and the cytokine milieu. Inflammation occurs through breakdown of the normal immunoregulatory mechanisms in the eye and brain. Although it is still unclear what triggers inflammation in both conditions, several sources of evidence suggest that they share similar risk factors and immunologic effector pathways.^{6,7}

Common risk factors for MS and IU

Environmental risk factors, including exposure to Epstein-Barr virus, smoking, northern latitude, and low vitamin D are associated with MS,⁷ with evidence for an immunoregulatory role of the gut microbiome.⁸ These risk factors are not linked to IU,

although the etiology of uveitis varies worldwide: 30%–50% of cases are caused by infection in developing nations, whereas a greater proportion are attributed to noninfectious, immune-mediated mechanisms in higher-income countries.³

The associations between MS and uveitis with infection support the hypothesis that they may be triggered by infectious agents in genetically susceptible individuals. Genome-wide association studies have identified loci accounting for up to 30% of an individual's risk of MS,⁷ and many overlap with genetic risk factors for IU, notably, human leukocyte antigen (HLA) class II genes, *HLA-DR15* and *HLA-DR-51*.⁴ Other shared genetic risk loci provide clues to immunologic effector pathways common to both disorders: tumor necrosis factor (*TNF*, rs361525, rs1800629), lymphotoxin alpha (rs909253), interleukin 6 (*IL-6*, rs1800795), *IL-2/IL-21* (rs6822844), *IL-2* receptor alpha (rs2104286, rs12722489), interferon regulatory factor 5 (rs10954213),^{7,9,10} and through one genetic linkage study, functional variants affecting *TNF* receptor superfamily members 10a and 13b (B cell-activating factor), G-protein subunit gamma transducing-1, alpha-2-macroglobulin domain containing-8, diacylglycerol kinase iota and reelin.¹¹ Further support for their role in MS and uveitis pathogenesis comes from animal models (section Common immunologic effector mechanisms in MS and IU, figures 1 and 2).

Common immunologic effector mechanisms in MS and IU

Experimental autoimmune uveitis (EAU) and experimental autoimmune encephalitis (EAE) are commonly used animal models of uveitis and MS, respectively, and there is evidence for cross-reactivity between the antigens used to precipitate them. Transient bilateral anterior uveitis occurs in EAE induced by myelin basic protein (MBP),¹² whereas panuveitis occurs in EAE induced with S100B.¹³ MBP is also used to induce EAU.¹⁴ These experimental data imply some commonality in the precipitants of MS and uveitis that is further supported by evidence of autoreactive T cells from patients with MS displaying proliferative responses to retinal arrestin.¹⁵

In the eye (figure 1), the ocular microenvironment normally favors T-cell differentiation to the regulatory FoxP3⁺ (Treg) phenotype, maintaining ocular immune privilege.¹⁶ Likewise, FoxP3⁺ Tregs, Tr1 cells, and a subset of regulatory B cells (Bregs)^{17,18} limit immune activation in the brain (figure 2). However, compartmentalization of autoantigens in the eye and brain impairs the development of peripheral tolerance in autoreactive T cells, which can then precipitate uveitis and MS relapses. Evidence from EAU models suggests activated

Figure 2 Model for MS immunopathogenesis and effects of immunotherapies on its mediators



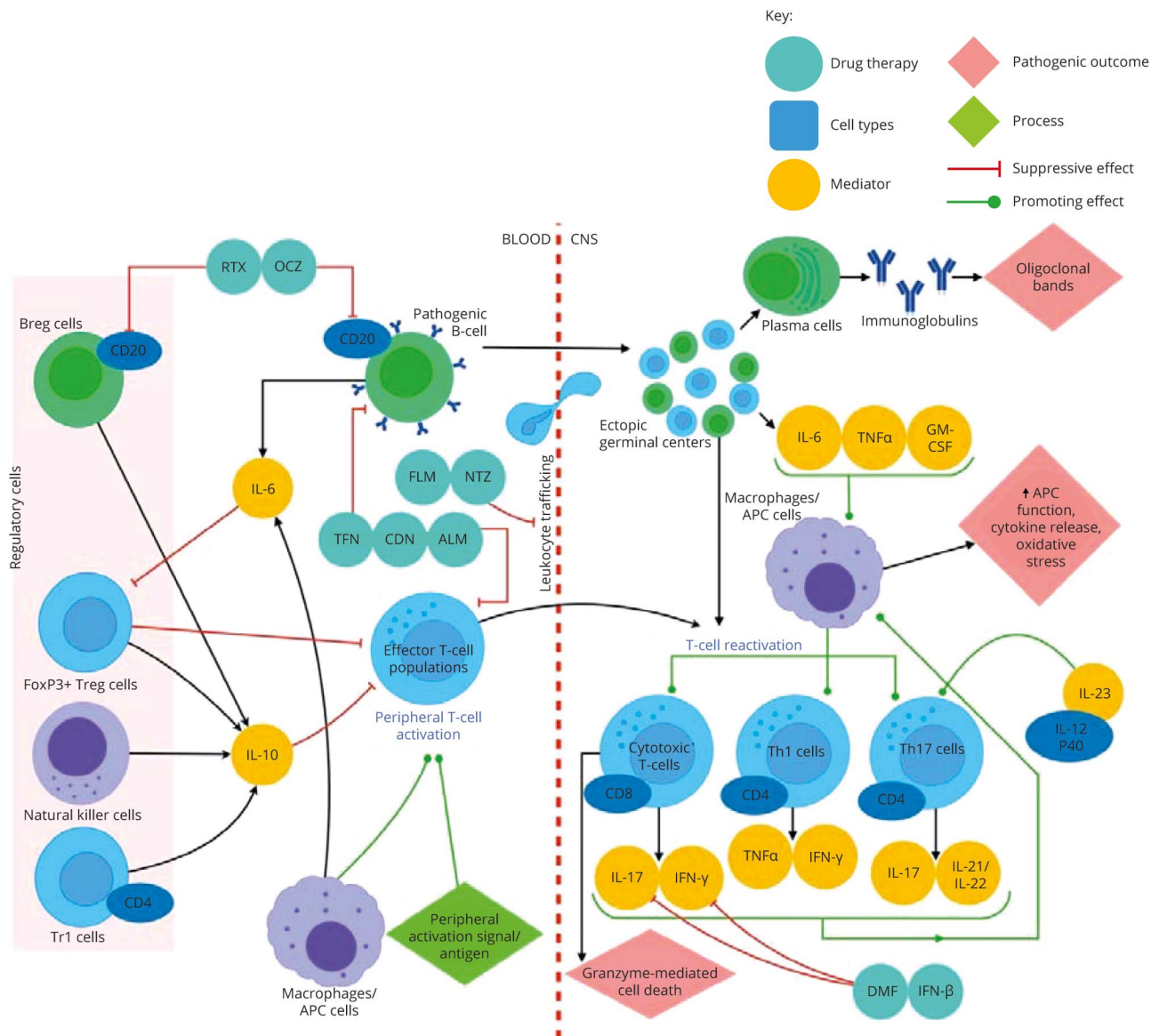

Episodes of acute demyelination in relapsing-remitting MS are mediated by T cells and B cells. The effector T cells are CD4⁺ Th1/Th17 cells, which release their respective lineage cytokines and promote further disease manifestations via their direct effects on CD8⁺ T cells and their indirect effects caused by cytokine release, for example, leading to the augmentation of APC function. They are activated in the periphery and reactivated in the CNS. Effector pathogenic B-cell populations form local lymphoid follicle-like collections within the CNS as disease becomes progressive, leading to the formation of plasma cells, which generate Igs and oligoclonal bands detected in the CNS. Innate immune cells such as APCs activate T-cell populations and are further activated by the cytokines released by CD4 T cells and pathogenic B cells. Natural killer cells have both pro- and anti-inflammatory roles in MS but form part of the regulatory milieu. Regulatory T-cell populations include the FoxP3⁺ Treg cells and CD4⁺ Tr1 cells, which produce anti-inflammatory cytokines and inhibit effector CD4⁺ T cells. Disease-modifying drugs for MS act by blocking leukocyte trafficking, e.g., FLM and NTZ, or they directly suppress pathogenic B cells and effector T-cell populations, e.g., TFN, CDN, and ALM, or they inhibit proinflammatory cytokines, e.g., IFN-β and DMF, or they suppress B cells by blocking CD20 activity, e.g., RTX and OCZ. ALM = alemtuzumab; APC = antigen-presenting cell; CDN = cladribine; DMF = dimethyl fumarate; FLM = fingolimod; IFN-β = interferon-beta; Ig = immunoglobulin; NTZ = natalizumab; OCZ = ocrelizumab; RTX = rituximab; TFN = teriflunomide.

MS lesions.²² Likewise, B-cell inflammatory infiltrates have been demonstrated in aqueous samples and chorioretinal biopsies from patients with active uveitis,^{6,23} and lymph node-like follicles can be found in the eyes of some patients with persistent uveitis.²⁴ Hence, similar immune cell populations (CD4⁺ Th1 and Th17 cells, CD8⁺ cytotoxic T cells, Tregs, B cells, macrophages, and NK cells) and cytokines (TNF, IFN γ , IL-2, IL-6, IL-10, IL-12, IL-17, and IL-21/22/23) are involved in the pathogenesis of MS and uveitis (summarized in figures 1 and 2).

Shared clinical features of MS and IU

Diagnostic criteria

IU accounts for 10%–20% of uveitis cases overall, but 61%–80% of MS-associated uveitis.^{3,11} At present, MS-associated uveitis is not defined separately from undifferentiated (formerly idiopathic) IU, a term normally reserved for anatomically defined IU that is not associated with infection or systemic diseases, like sarcoidosis or Behçet

Figure 3 Fundal changes associated with intermediate uveitis and the complications of treatment



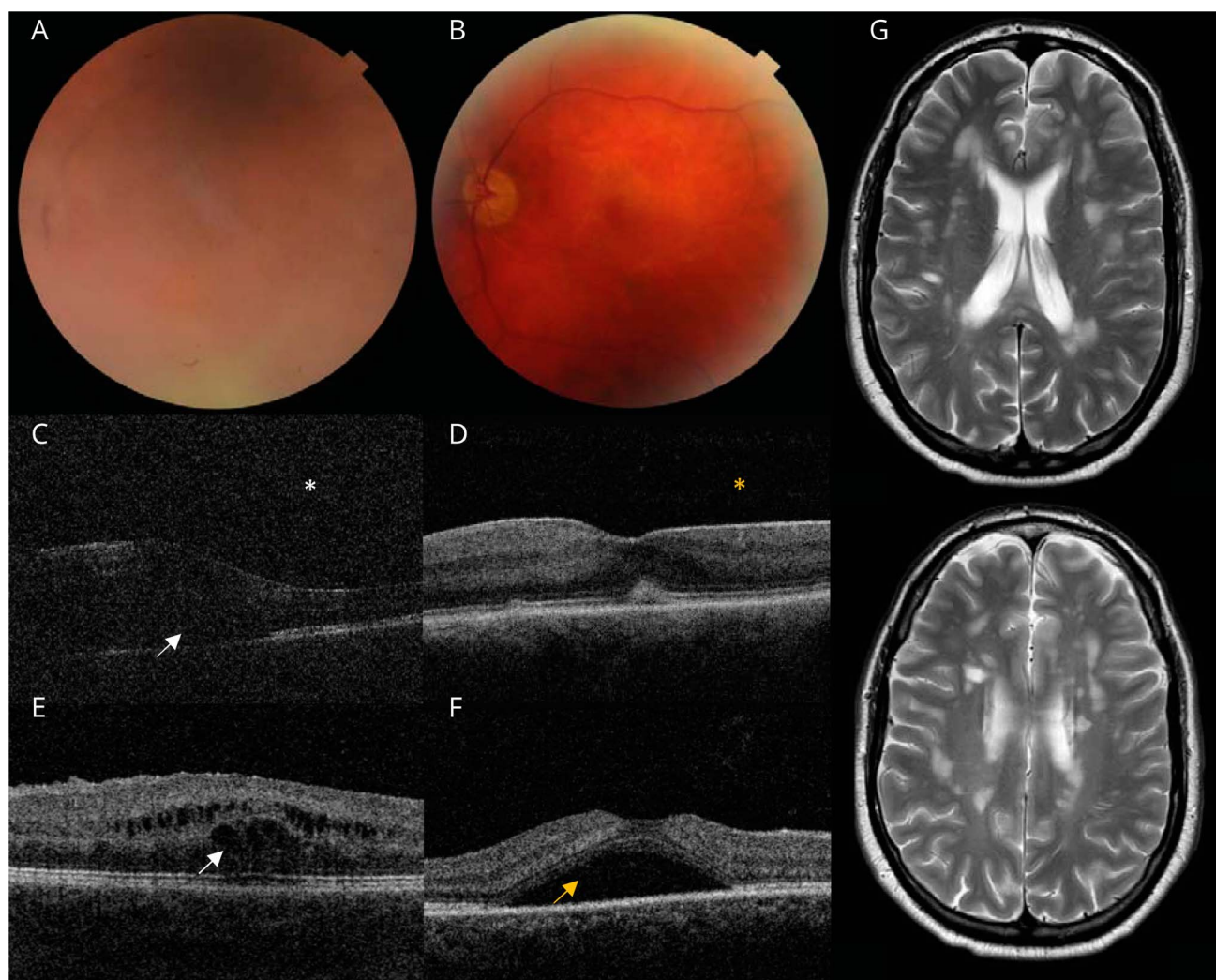

Fundus photographs (A and B) and corresponding OCT images (C and D) taken from the same patient before (A and C) and after (B and D) treatment for IU. (A and C) Pretreatment images show how severe active vitritis makes the fundal view hazy (A) and blur OCT images of the retina (C). The white asterisk highlights the appearance of vitritis on OCT, which looks like a gray snowstorm. The white arrow points to coincident neuroretinitis causing retinal thickening in the same patient. (B and D) Posttreatment images show how the resolution of active vitritis mean that the fundal view (B) and OCT image of the retina (D) become clearer and the vitreous appears black (yellow asterisk). (E) OCT image showing cystoid macular edema: a complication of IU and fingolimod. The white arrow points to intraretinal cystic spaces and retinal thickening. (F) OCT image of central serous chorioretinopathy: a complication of steroid treatment. The yellow arrow points to subretinal fluid. (G) Two MRI brain slices from the same patient who developed demyelination following exposure to anti-TNF biologic therapy, demonstrating high T2 signal in the periventricular and deep white matter. Images are supplied courtesy of Dr. C. Rice, Dr. L. Kobayter, and Mr. T. Burke. IU = intermediate uveitis; OCT = optical coherence tomography.

disease.² This is because a sizable proportion of people first diagnosed with IU might develop MS several years later.⁴ Neuroimaging is not currently recommended for patients with IU unless they already have neurologic symptoms or signs or they are being evaluated for certain biologic therapies (section Recommendations for management of MS-associated IU).²⁵ Consequently, there are no known predictive clinical or investigation findings to identify those people with IU at greater risk of developing MS later. Because of the difficulties in defining MS-associated IU in patients who do not already have MS, the most conservative approach is to use the latest 2017 McDonald criteria for MS⁵ and the anatomic definition of undifferentiated IU by the Standardization of Uveitis Nomenclature Group.²

Shared clinical symptoms and signs

The clinical presentation of IU differs from demyelinating lesions of the afferent and efferent visual pathways. Patients with IU may be asymptomatic for several years or develop symptoms insidiously. The most common symptoms (if they occur) are floaters, blurred vision, pain, photophobia, and red eye. Although symptoms of eye pain, blurred vision, and photophobia are also experienced by patients with acute optic neuritis (which affects 30%–50% of patients with MS),²⁶ they normally start to improve spontaneously after a few weeks, although some degree of optic atrophy, reduced acuity, color vision, visual field, and contrast sensitivity may be long-term outcomes. In contrast, symptoms of IU tend to persist

Table 1 Disease-modifying therapies for MS

Therapy	Mechanism of action	Clinical and experimental evidence	Visual side effects
Interferon-beta	Cytokine with pleiotropic effects, appears to limit the actions of IL-17 and IFN-gamma.	Reduced inflammation in EAE. ^{e1,e2} Evidence from trials of reduced disease progression in RRMS. ^{e3-5}	Interferon-related retinopathy. Higher risk in patients with diabetes and hypertension.
Glatiramer	A synthetic polypeptide, competes with myelin antigens for T-cell presentation. ^{e6}	Inhibited EAE induction in different species. ^{e6} Evidence from trials of reduced disease progression in RRMS. ^{e7}	No significant visual side effects.
Teriflunomide	Inhibits B- and T-cell proliferation by inhibition of pyrimidine synthesis.	Reduced demyelination and inflammation in the RRMS animal model. ^{e8} Reduced relapse rate of RRMS. ^{e9,e10}	No visual side effects.
Cladribine	T- and B-cell depletion via impaired DNA metabolism. ^{e11}	Attenuated EAE by interfering with IL-beta-1 activity. ^{e12} Reduced relapse rate in RRMS. ^{e13}	No significant visual side effects.
Natalizumab	mAb interfering with leukocyte migration via inhibition of alpha4-integrin	Reduction of activated lymphocyte migration in EAE. ^{e14} Reduced relapse rate, disability progression, and demyelination on MRI scans in RRMS. ^{e15,16}	PML can manifest with visual symptoms. ^{e17}
Dimethyl fumarate	Immune modulation and upregulation of the transcription factor Nrf2.	Suppresses IFN-gamma and IL-17-producing CD4 ⁺ cells in EAE. ^{e18} Reduced relapse rate in RRMS. ^{e19,e20}	PML has been linked to DMF.
Fingolimod	Nonselective S1P receptor modulator, limits lymphocyte trafficking.	Inhibits EAE disease development. ^{e21,e22} Reduced RRMS inflammatory disease activity, limited effect on disability. ^{e23,e24}	Macular edema in <0.5%. PML.
Siponimod^{e25}	Selective S1P receptor modulator. Similar mechanism to fingolimod.	Reduced inflammatory disease activity in RRMS ^{e26} and disability progression in patients with SPMS. ^{e25}	Macular edema in 2%. Possible risk of PML.
Alemtuzumab^{e27}	Anti-CD52 monoclonal antibody causing T- and B-lymphocyte depletion.	Reduced demyelination and axonal loss in EAE. ^{e28} Reduced RRMS disease progression and relapse rate. ^{e29-31}	Autoimmune diseases, particularly thyroid disease.
Rituximab*	Anti-CD20 monoclonal antibodies predominantly targeting maturing B-cell populations.	Evidence of efficacy in PPMS and RRMS. ^{e32,e33}	No significant visual side effects.
Ocrelizumab*		Patients with PPMS and RRMS had reduced rates of clinical and MRI progression. ^{e34,e35}	
Mitoxantrone*	Topoisomerase II inhibiting chemotherapy agent.	Prevents EAE onset if administered during the induction phase. ^{e36,e37} Reduced relapse rate and progression in RRMS, SPMS, and PPMS. ³⁸⁻⁴⁰	Acute promyelocytic leukemia can present with visual symptoms.
Stem cell therapy	Autologous hematopoietic stem cell transplant following immunoablation	Evidence for reduced relapse rate and progression in multicenter trials for RRMS. ^{e41} Ongoing trials for PPMS and SPMS.	Cataract formation

Abbreviations: EAE = experimental autoimmune encephalitis; mAb = monoclonal antibody; PML = progressive multifocal leukoencephalopathy; PPMS = primary progressive MS; RRMS = relapsing-remitting MS; SPMS = secondary progressive MS.

All therapies in the table are used to treat RRMS.

Starred therapies (*) are also used in management of PPMS and SPMS.

without treatment and are more likely to be confused with chronic optic neuropathy associated with progressive forms of MS.²⁶ However, IU is not associated with an RAPD, unless it becomes complicated by optic disc edema (which is uncommon). Nor is undifferentiated IU associated with any neurologic symptoms. Examination findings include vitreous opacities (snowballs), exudates around the vitreous base or ora serrata (snowbanking), and peripheral periphlebitis, sometimes associated with vitreous hemorrhages.²⁷

Clinical course

Although IU typically affects both eyes, it usually has a good long-term visual prognosis. For example, the Multicenter Uveitis Steroid Trial found that patients with IU had a relatively good prognosis,

except when macular thickening and edema were detected on optical coherence tomography (OCT) scans combined with active inflammation (figure 3C).²⁸ Moreover, a retrospective case review at a tertiary center found that 22.5% of patients with IU did not require treatment, and 60% had relatively preserved visual acuity after 10 years of follow-up.²⁹ Hence, the aim of management is to treat sight-threatening features (not uncomplicated or asymptomatic IU) such as glaucoma, cataract, epiretinal membrane, optic disc edema, retinal vasculitis, and retinal detachment. As these complications can develop insidiously, regular follow-up by an ophthalmologist is required to manage them.

Typically, the onset of MS-associated IU is in middle age. Patients with MS-associated IU are more commonly female

with relapsing-remitting MS (RRMS); however, these features likely reflect the female preponderance and higher prevalence of RRMS overall. The prevalence of periphlebitis and other vasculitic changes in the retinal periphery is reportedly higher in patients with IU with MS compared with those without, although their clinical significance is uncertain because the visual prognosis of IU in patients with or without MS appears to be similar.²⁹

It is not known whether IU is a predictor of worse MS disability as reports have been conflicting.^{4,30} A thinner retinal nerve fiber layer on OCT imaging is linked to worse MS disability,³¹ but because patients were not stratified by those with or without IU, the association is likely to reflect previous episodes of optic neuritis rather than IU. The relapse rate is higher in patients with MS with uveitis in clinical trials of fingolimod.³² Hence, it is possible that patients with MS-associated IU may have different MS prognostic or treatment outcomes, but the evidence in this area is still lacking.

Shared treatment approaches in the management of MS and IU

Available treatments for MS and IU aim to reduce symptoms and cumulative visual or neurologic disability, but the complications of treatment can also affect visual and neurologic function (tables 1 and 2). The unintended consequences of treatment need careful differentiation from disease relapses or progression because their management will differ.³³ The multidisciplinary management of patients by a neurologist and ophthalmologist is recommended for the best outcomes.

Management of acute relapses of MS and IU

In the acute setting, MS relapses and sight-threatening inflammation in IU are both managed with corticosteroids. Oral or IV methylprednisolone will shorten the duration of an MS relapse, but does not have any meaningful impact on long-term neurodisability.⁵ Systemic steroids are used to treat acute relapses of IU; but unlike MS, intraocular inflammation is amenable to local therapy. Topical steroid drops do not penetrate the posterior segment of the eye, but periocular steroid injections or intravitreal injection of steroid implant are viable alternatives, which avoid the side effects of systemic corticosteroids. Moreover, the effects of intravitreal steroid implants can last up to 6 months.³⁴

Important considerations are the possible complications of corticosteroid treatment and how they may be distinguished from relapses of MS or IU. Corticosteroids can cause systemic symptoms that may be confused with progressive neurodisability from MS. Likewise, frequent or chronic treatment with local or systemic corticosteroids can cause sight-threatening complications, like cataract, glaucoma and, central serous chorioretinopathy (CSCR).

Cataracts cause progressive reduction in visual acuity, contrast sensitivity, night vision, and color perception, which might be

confused with optic neuropathy. Nevertheless, cataracts are not a contraindication to steroid treatment, and cataract surgery will restore vision. Glaucoma also causes insidious visual loss that is largely asymptomatic until advanced. It is a progressive optic neuropathy that is distinguished from demyelinating optic neuropathy based on characteristic optic nerve cupping. However, glaucoma can be treated medically and/or surgically to prevent permanent visual loss and represents a relative contraindication to local steroid treatment.³³ Importantly, cataracts and glaucoma are also common sight-threatening complications of IU.

CSCR is another complication of local/systemic steroid treatment. The population incidence of CSCR is 9.9 per 100,000 in men and 1.7 per 100,000 in women, but among patients on long-term steroids, the prevalence is as high as 1%–6%.³⁵ CSCR causes symptoms of visual distortion and central visual loss, and OCT imaging shows subretinal fluid in the central macular region (figure 3F). The condition is generally reversible following steroid withdrawal, but represents a relative contraindication to steroid treatment because chronic CSCR can lead to permanent visual loss.³⁵ Without OCT imaging, the condition may be confused with macular edema associated with active inflammation in IU or the side effect of certain disease modifying drugs (DMDs) for MS, e.g., fingolimod (figure 3E, section Immunomodulatory drugs for MS and IU).

Immunomodulatory drugs for MS and IU

Patients with MS with frequent relapses and patients with IU with sight-threatening or steroid-resistant disease may require additional immunomodulatory therapies. Several DMDs are now available to reduce the frequency of relapses in RRMS, and recent trials have shown promise for ocrelizumab and siponimod in primary and secondary progressive MS^{18,36,37} (summarized in figure 2 and table 1). Similarly, a range of immunomodulatory treatments for the whole spectrum of uveitic disorders is available for inflammation refractory to local or systemic steroids (summarized in table 2 and figure 1).³⁸ As large clinical trials of medical treatments for uveitis normally include heterogeneous groups of patients with different uveitis subtypes, the choice of medical treatment for IU specifically is more difficult. Expert consensus statements are available, albeit not specific to IU.³⁸ Most first-line immunosuppressants used to treat uveitis act by suppressing T- and B-cell activation and/or proliferation. Anti-TNF biologic therapies are usually reserved for patients with uveitis with disease refractory to first-line immunosuppressants, but there is a risk of precipitating demyelination (see below).³⁸ The case for first-line anti-TNF treatment is stronger in patients with uveitis with other systemic diseases like Behçet disease.

Few studies have specifically examined the impact of established treatments for IU on MS or MS on IU, but as many immunomodulatory treatments for MS and uveitis target the same effector cells and/or leukocyte trafficking from the

Table 2 Immunomodulatory therapies for the treatment of uveitis

Therapy	Mechanism of action	Clinical and experimental evidence	Neurologic side effects
Methotrexate	Antimetabolite inhibiting dihydrofolate reductase and folate metabolism and thymidine synthesis.	Inhibited development of EAU in guinea pigs. ^{e42} Steroid-sparing effect to control inflammation in uveitis. ^{e43-45}	Nonspecific neurologic side effects.
Azathioprine	Antimetabolite, mercaptopurine derivative inhibiting DNA replication, and purine synthesis.	Moderate inflammation control as steroid-sparing agent. ^{e46-48}	Risk of progressive multifocal leukoencephalopathy
Mycophenolate mofetil	Antimetabolite, inosine monophosphate dehydrogenase, and cytostatic effect on T and B lymphocytes.	Inhibited EAU in mice. ^{e49} Inflammation control and steroid-sparing effect in uveitis. ^{e50-52}	Nonspecific neurologic side effects. Risk of progressive multifocal leukoencephalopathy.
Ciclosporin	Inhibits IL-2-dependent T-lymphocyte activation by calcineurin inhibition.	Inhibited EAU manifesting in Lewis rats and guinea pigs. ^{e53,e54} Inflammation control and steroid-sparing effect. ^{e55,e56}	Seizures and encephalopathy. Optic disc swelling reported.
Tacrolimus	Inhibits IL-2-dependent T-lymphocyte activation by calcineurin inhibition.	Inhibited EAU in rats. ^{e57} Inflammation control and steroid-sparing effect in uveitis. ^{e56,58}	Confusion, encephalopathy, psychomotor disturbance, psychosis, and seizure.
Cyclophosphamide	Alkylating agent, cross-linking DNA strands leading to reduced DNA synthesis.	Cyclophosphamide inhibited EAU in mice. ^{e49} Inflammation control and steroid-sparing effect in uveitis. ^{e59,e60}	Reversible posterior leukoencephalopathy syndrome in <1% of treated patients. Neurotoxic.
Anti-TNF (adalimumab, infliximab, and certolizumab)	mAb to TNF-alpha.	Anti-TNF-alpha serum inhibited EAU in mice. ^{e61} Strong evidence of inflammation control and steroid-sparing effect in uveitis. ^{e62-65}	Nonspecific neurologic side effects. Rare side effects include Guillain-Barre syndrome, stroke, optic neuritis, and demyelination.
Secukinumab	mAb inhibiting IL-17A.	Anti-IL17 mAb inhibited EAU development in rats but lower efficacy in uveitis. ^{e66,e67}	No directly neurotoxic side effects reported.
Tocilizumab	mAb inhibited IL-6 by binding to IL-6R.	Anti-IL6R mAb inhibited EAU in mice. ^{e68} Moderate evidence for inflammation control in uveitis. ^{e69}	Demyelination in a patient previously treated with anti-TNF. ^{e70}
Interferons	Interferons alpha and beta are cytokines with pleiotropic effects and an important role in interfering with viral replication.	IFN beta reduced the severity of EAU in rats. ^{e71} Moderate evidence of effect of interferon alpha. ^{e72,e73} There is limited evidence for a therapeutic effect from interferon-beta. ^{e74}	Interferons alpha and beta cause mood changes, confusion, sleep impairment, memory changes, stroke, hallucinations, and psychosis.

Abbreviations: EAU = experimental autoimmune uveitis; IL-6 = interleukin 6; mAb = monoclonal antibody.

blood to the CNS, there is great potential for these agents in treating patients with coexistent disease. IFN- α is an effective treatment for uveitis, particularly associated with Behçet disease, but there is weaker evidence for the efficacy of IFN- β in uveitis.³⁸ Isolated case reports and retrospective studies have reported improvements in patients with IU coincidentally started on glatiramer acetate or mycophenolate mofetil (MMF) for the management of MS, although evidence for MMF is much stronger in uveitis than MS. Azathioprine has been used to treat both MS and uveitis, but the evidence base is weaker.³⁸⁻⁴⁰ Studies of EAU support the use of fingolimod during active uveitis,⁴¹ but as human clinical trial data are currently lacking, one must weigh the benefits against the risk of ocular complications (see below). Furthermore, the relapse rate is higher in patients with MS with uveitis in clinical trials of fingolimod.³² More recently, anti-IL-6 receptor monoclonal antibodies (tocilizumab) and anti-IL-17 therapy (secukinumab) have been considered as additional options for treatment-refractory uveitis.⁴² Tocilizumab reduces inflammation in EAE and has been used to

treat patients with neuromyelitis optica, suggesting that tocilizumab might be a good option in the treatment of both conditions.^{43,44} In 1 patient with tumefactive MS, treatment with natalizumab led to near-complete resolution of coincident IU,⁴⁵ but there are no clinical trials supporting the use of natalizumab in IU. Alemtuzumab, which inhibits the activation of effector T cells in the peripheral circulation, has been reported to improve treatment-refractory uveitis.⁴⁶ Furthermore, anti-CD20 therapies have been shown to be independently effective in uveitis and MS.^{18,47}

The main limitation for using DMDs designed for MS to treat patients with uveitis is the risk of causing visual complications. These complications need to be distinguished from demyelinating optic neuropathy and IU (table 1). Macular edema associated with S1P inhibitors is the most significant: approximately 0.2% of patients on fingolimod develop macular edema within the first 6 months of treatment, and the incidence may be higher in patients with diabetes mellitus. Baseline OCT imaging is recommended before initiation of

Table 3 Management recommendations for patients with intermediate uveitis and/or MS

Patients with MS with no history of IU
Normal practice: refer for an ophthalmic assessment if new symptoms develop of visual blurring, distortion, floaters, or red eye to evaluate whether uveitis or complications of DMDs are the cause of symptoms.
Patients with MS who later develop IU
Consider local therapies for IU, such as an intravitreal steroid implant, to control intraocular inflammation. Role for MDT to discuss optimum management of dual pathology.
Patients with IU with no history of MS
Normal practice: refer for neurology opinion if new neurologic symptoms or signs develop.
Recommend MRI of the brain to screen for white matter lesions consistent with demyelination if considering starting an anti-TNF agent. Radiologically isolated syndrome is a relative contraindication for anti-TNF treatment: refer to a neurologist to assess any new signs of possible demyelination.
Patients with IU who later develop demyelination
If already on anti-TNF treatment, this should be stopped. Refer to a neurologist for the assessment of demyelination and appropriate treatment.
Monitor IU and adjust management based on any therapy initiated by a neurologist. Role for MDT to discuss optimum management of dual pathology.
Patients with MS and IU demonstrating progression on treatments recommended above.
Role for MDT to consider use of therapies with potential for dual benefit in both conditions, e.g., interferon-beta, glatiramer, antimetabolites (mycophenolate and azathioprine), or biologics such as natalizumab, alemtuzumab, rituximab, and ocrelizumab.
Abbreviations: IU = intermediate uveitis; MDT = multi-disciplinary team.

fingolimod treatment, with a second evaluation at 3–4 months.⁴⁸ Symptoms of fingolimod-induced macular edema are identical to macular edema associated with IU and similar to CSCR but resolve following the withdrawal of fingolimod. Hence, OCT imaging is indicated in patients with MS who develop visual distortion or central visual loss to differentiate between the complications of IU, DMDs like fingolimod, and corticosteroid treatment (figure 3).

Similarly, all of the immunomodulatory treatments used to treat IU can cause neurologic side effects, and many of these could be confused with the onset of MS symptoms (table 2). Nonspecific neurologic symptoms such as confusion, dizziness, paresthesia, and muscle weakness are common. Furthermore, complications arise because of increased immunosuppression and the associated risks of JC viral infection and neoplasia.

An additional concern among ophthalmologists is the risk of precipitating new-onset demyelination and MS following treatment with biologic therapies. Experimental evidence that anti-TNF agents were effective in EAE led to clinical trials that paradoxically showed anti-TNF agents precipitated and exacerbated demyelination in patients with MS (figure 3G).⁴⁹ There are also reports of CNS demyelination in patients with rheumatoid arthritis treated with tocilizumab.^{42,50} Why anti-TNF and anti-IL-6 receptor agents might precipitate demyelination in people not known to have MS or exacerbate demyelination in those who do is unclear, but underline the caveats of evidence derived from animal models. Consequently, ongoing caution and surveillance are required when using biological therapies to treat uveitis.

Recommendations for management of MS-associated IU

There are several challenges for clinicians managing patients with MS and IU. First, it is difficult to detect uncomplicated IU in patients with MS without ophthalmic equipment or expertise. Second, the complications of chronic intraocular inflammation, e.g., cataract, glaucoma, and macular edema, are also complications of treatments for MS and IU, e.g., corticosteroids and fingolimod. In addition, several DMDs for MS cause visual side effects that could be confused with episodes of demyelination and the complications of IU or its treatment. Likewise, treatments for uveitis can cause neurologic side effects and demyelination. Multidisciplinary team working between ophthalmologists and neurologists is, therefore, key to ensuring better treatment outcomes for patients with MS and IU.

In patients with MS who are naive to DMDs, the development of IU is not an indication to start DMDs; management should be tailored to that required for uveitis. In patients with MS already on DMDs, local therapies for IU such as intravitreal dexamethasone implants are likely to work best to treat local inflammation while avoiding additional systemic side effects from escalating immunomodulatory treatment. Decisions regarding changes to DMDs for MS would also benefit from ophthalmology input to optimize the management of both conditions.

For patients with IU treated with anti-TNF agents who later develop demyelination, it is not clear whether these demyelinating episodes would have occurred in these patients regardless of whether they were treated with anti-TNF agents

or not. This is because it is still not known whether IU is an early manifestation of MS or whether demyelination is purely a complication of anti-TNF treatment in those who would never have developed demyelination otherwise. Our recommendation is that all patients with IU have a brain MRI scan to determine their risk of developing clinically relevant demyelination before the introduction of anti-TNF therapy. For those patients with white matter lesions suggestive of demyelination (figure 3G), we consider anti-TNF therapy to be contraindicated pending further neurologic assessment, and all other treatment options for uveitis should be explored instead.

In patients with coexistent MS and IU, based on our current understanding of their pathophysiology, informed by disease models, case reports, and clinical trials, it is possible to make tentative recommendations for treatments that target specific aspects of the immune response common to both conditions. There is evidence pointing to the dual efficacy of IFN β , glatiramer acetate, MMF, natalizumab, alemtuzumab, and anti-CD20 therapies in the treatment of both MS and IU, suggesting that treatments, which target leukocyte trafficking, B cells, or effector T cells in the peripheral circulation, may be most effective (table 3). However, there is a need for additional clinical trials in this area.

Conclusions

MS and IU are both immune-mediated inflammatory diseases affecting immune-privileged sites in the eye and brain. Both disorders share similar immunopathogenic mechanisms, and, consequently, many of the same treatments are effective in the treatment of acute relapses and chronic inflammation in MS and IU, with the clear exception of anti-TNF therapies. An important consideration is that many of the treatments for MS and IU can cause visual and neurologic side effects and complications that may be confused with progression of either disease without careful examination, imaging and multidisciplinary team working between ophthalmologists and neurologists. However, there is a need for additional clinical trials to optimize management.

Study funding

A. Abraham is funded by a National Institute for Health Research (NIHR), Academic Clinical Fellowship. A. Dick is supported from the NIHR Biomedical Research Centre based at Moorfields Eye Hospital NHS Foundation Trust and University College London Institute of Ophthalmology.

Disclosure

The authors report no disclosures. Go to [Neurology.org/NN](https://www.neurology.org/NN) for full disclosures.

Publication history

Received by *Neurology: Neuroimmunology & Neuroinflammation* July 9, 2020. Accepted in final form September 10, 2020.

Appendix Authors

Name	Location	Contribution
Alan Abraham, MBChB, MRCP	Bristol, UK	Drafted, designed, and revised the manuscript for intellectual content and designed illustrated figures
Lindsay Nicholson, PhD, FRCP	Bristol, UK	Reviewed and revised the manuscript for intellectual content
Andrew Dick, MD, FMedSci, FRCOphth	Bristol, UK	Revised the manuscript for intellectual content and analysis
Claire Rice, PhD, FRCP	Bristol, UK	Drafted and revised the manuscript for intellectual content and analysis
Denize Atan, PhD, MRCP, FRCOphth	Bristol, UK	Design, concept of the manuscript, and drafted and revised for intellectual content

References

- Thorne JE, Suhler E, Skup M, et al. Prevalence of noninfectious uveitis in the United States: a claims-based analysis. *JAMA Ophthalmol* 2016;134:1237–1245.
- Standardization of uveitis nomenclature for reporting clinical data. Results of the first international workshop. *Am J Ophthalmol* 2005;140:509–516.
- Tsirouki T, Dastiridou A, Symeonidis C, et al. A focus on the epidemiology of uveitis. *Ocul Immunol Inflamm* 2018;26:2–16.
- Olsen TG, Frederiksen J. The association between multiple sclerosis and uveitis. *Surv Ophthalmol* 2017;62:89–95.
- Thompson AJ, Baranzini SE, Geurts J, Hemmer B, Ciccarelli O. Multiple sclerosis. *Lancet* 2018;391:1622–1636.
- Forrester JV, Kuffova L, Dick AD. Autoimmunity, autoinflammation, and infection in uveitis. *Am J Ophthalmol* 2018;189:77–85.
- Olsson T, Barcellos LF, Alfredsson L. Interactions between genetic, lifestyle and environmental risk factors for multiple sclerosis. *Nat Rev Neurol* 2017;13:25–36.
- Burton A. Multiple sclerosis: what's it got to do with your guts? *Lancet Neurol* 2018;17:207–208.
- Lindner E, Weger M, Steinwender G, et al. IL2RA gene polymorphism rs2104286 A>G seen in multiple sclerosis is associated with intermediate uveitis: possible parallel pathways? *Invest Ophthalmol Vis Sci* 2011;52:8295–8299.
- Wang Q, Su G, Tan X, et al. UVEOGENE: an SNP database for investigations on genetic factors associated with uveitis and their relationship with other systemic autoimmune diseases. *Hum Mutat* 2019;40:258–266.
- de-la-Torre A, Silva-Aldana CT, Muñoz-Ortiz J, et al. Uveitis and multiple sclerosis: potential common causal mutations. *Mol Neurobiol* 2019;56:8008–8017.
- de Vos AF, Dick AD, Klooster J, Broersma L, McMenamin PG, Kijlstra A. Analysis of the cellular infiltrate in the iris during experimental autoimmune encephalomyelitis. *Invest Ophthalmol Vis Sci* 2000;41:3001–3010.
- Kojima K, Berger T, Lassmann H, et al. Experimental autoimmune panencephalitis and uveoretinitis transferred to the Lewis rat by T lymphocytes specific for the S100 beta molecule, a calcium binding protein of astroglia. *J Exp Med* 1994;180:817–829.
- Adamus G, Amundson D, Vainiene M, et al. Myelin basic protein specific T-helper cells induce experimental anterior uveitis. *J Neurosci Res* 1996;44:513–518.
- Forooghian F, Cheung RK, Smith WC, O'Connor P, Dosch HM. Enolase and arrestin are novel nonmyelin autoantigens in multiple sclerosis. *J Clin Immunol* 2007;27:388–396.
- Keino H, Horie S, Sugita S. Immune privilege and eye-derived T-regulatory cells. *J Immunol Res* 2018;2018:1679197.
- Dendrou CA, Fugger L, Friese MA. Immunopathology of multiple sclerosis. *Nat Rev Immunol* 2015;15:545.
- Baecher-Allan C, Kaskow BJ, Weiner HL. Multiple sclerosis: mechanisms and immunotherapy. *Neuron* 2018;97:742–768.
- Forrester JV, McMenamin PG, Dando SJ. CNS infection and immune privilege. *Nat Rev Neurosci* 2018;19:655–671.
- Kaskow BJ, Baecher-Allan C. Effector T cells in multiple sclerosis. *Cold Spring Harbor Perspect Med* 2018;8:a029025.
- Baranzini SE, Jeong MC, Butunoi C, Murray RS, Bernard CC, Oksenberg JR. B cell repertoire diversity and clonal expansion in multiple sclerosis brain lesions. *J Immunol* 1999;163:5133–5144.
- Van Kaer L, Postoak JL, Wang C, Yang G, Wu L. Innate, innate-like and adaptive lymphocytes in the pathogenesis of MS and EAE. *Cell Mol Immunol* 2019;16:531–539.
- Smith JR, Stempel AJ, Bharadwaj A, Appukuttan B. Involvement of B cells in non-infectious uveitis. *Clin Transl Immunol* 2016;5:e63.
- Epps SJ, Coplin N, Luthert PJ, Dick AD, Coupland SE, Nicholson LB. Features of ectopic lymphoid-like structures in human uveitis. *Exp Eye Res* 2020;191:107901.
- Petrushkin H, Kidd D, Pavesio C. Intermediate uveitis and multiple sclerosis: to scan or not to scan. *Br J Ophthalmol* 2015;99:1591–1593.

26. Frohman EM, Frohman TC, Zee DS, McColl R, Galetta S. The neuro-ophthalmology of multiple sclerosis. *Lancet Neurol* 2005;4:111–121.
27. Guly CM, Forrester JV. Investigation and management of uveitis. *BMJ* 2010;341:c4976.
28. Kempen JH, Van Natta ML, Altaweel MM, et al. Factors predicting visual acuity outcome in intermediate, posterior, and panuveitis: the multicenter uveitis steroid treatment (MUST) trial. *Am J Ophthalmol* 2015;160:1133–1141.e9.
29. Ness T, Boehringer D, Heinzelmann S. Intermediate uveitis: pattern of etiology, complications, treatment and outcome in a tertiary academic center. *Orphanet J Rare Dis* 2017;12:81.
30. Schmidt S, Wessels L, Augustin A, Klockgether T. Patients with multiple sclerosis and concomitant uveitis/periphlebitis retinae are not distinct from those without intraocular inflammation. *J Neurol Sci* 2001;187:49–53.
31. Gordon-Lipkin E, Chodkowski B, Reich D, et al. Retinal nerve fiber layer is associated with brain atrophy in multiple sclerosis. *Neurology* 2007;69:1603–1609.
32. Lim LL, Silva DG, Lo TC, Pimentel RS, Butzkueven H, Hall AJ. Uveitis in patients with multiple sclerosis in clinical trials of fingolimod: incidence, prevalence, and impact on disease course. *Ophthalmology* 2019;126:438–444.
33. Heath G, Airoyd A, Gale RP. The ocular manifestations of drugs used to treat multiple sclerosis. *Drugs* 2017;77:303–311.
34. Kempen JH, Kempen JH, Altaweel MM, et al. Benefits of systemic anti-inflammatory therapy versus fluocinolone acetonide intraocular implant for intermediate uveitis, posterior uveitis, and panuveitis: fifty-four-month results of the multicenter uveitis steroid treatment (MUST) trial and follow-up study. *Ophthalmology* 2015;122:1967–1975.
35. Liew G, Quin G, Gillies M, Fraser-Bell S. Central serous chorioretinopathy: a review of epidemiology and pathophysiology. *Clin Exp Ophthalmol* 2013;41:201–214.
36. Macaron G, Ontaneda D. Diagnosis and management of progressive multiple sclerosis. *Biomedicines* 2019;7:56.
37. Kappos L, Bar-Or A, Cree BAC, et al. Siponimod versus placebo in secondary progressive multiple sclerosis (EXPAND): a double-blind, randomised, phase 3 study. *Lancet (London, England)* 2018;391:1263–1273.
38. Dick AD, Rosenbaum JT, Al-Dhibi HA, et al. Guidance on noncorticosteroid systemic immunomodulatory therapy in noninfectious uveitis: fundamentals of care for Uveitis (FOCUS) initiative. *Ophthalmology* 2018;125:757–773.
39. Velazquez-Villoria D, Macia-Badia C, Segura-Garcia A, et al. Efficacy of immunomodulatory therapy with interferon-beta or glatiramer acetate on multiple sclerosis-associated uveitis. *Arch Soc Esp Oftalmol* 2017;92:273–279.
40. Hedayatfar A, Falavarjani KG, Soheilani M, et al. Mycophenolate mofetil for the treatment of multiple sclerosis-associated uveitis. *Ocul Immunol Inflamm* 2017;25:308–314.
41. Copland DA, Liu J, Schewitz-Bowers LP, et al. Therapeutic dosing of fingolimod (FTY720) prevents cell infiltration, rapidly suppresses ocular inflammation, and maintains the blood-ocular barrier. *Am J Pathol* 2012;180:672–681.
42. Lopalco G, Fabiani C, Sota J, et al. IL-6 blockade in the management of non-infectious uveitis. *Clin Rheumatol* 2017;36:1459–1469.
43. Brod SA, Bauer VL. Ingested (oral) tocilizumab inhibits EAE. *Cytokine* 2014;68:86–93.
44. Ringelstein M, Ayzenberg I, Harmel J, et al. Long-term therapy with interleukin 6 receptor blockade in highly active neuromyelitis optica spectrum disorder. *JAMA Neurol* 2015;72:756–763.
45. Roemer S, Bissig A, Rocca A, Du Pasquier R, Guex-Crosier Y. Efficacy of natalizumab in intermediate uveitis related to multiple sclerosis: a case report. *Klin Monbl Augenheilkd* 2018;235:476–477.
46. Dick AD, Meyer P, James T, et al. Campath-1H therapy in refractory ocular inflammatory disease. *Br J Ophthalmol* 2000;84:107–109.
47. Miserocchi E, Modorati G. Rituximab for noninfectious uveitis. *Dev Ophthalmol* 2012;51:98–109.
48. Mandal P, Gupta A, Fusi-Rubiano W, Keane PA, Yang Y. Fingolimod: therapeutic mechanisms and ocular adverse effects. *Eye (Lond)* 2017;31:232.
49. TNF neutralization in MS: results of a randomized, placebo-controlled multicenter study. The lenercept multiple sclerosis study group and the University of British Columbia MS/MRI Analysis Group. *Neurology* 1999;53:457–465.
50. Beauchemin P, Carruthers R. MS arising during tocilizumab therapy for rheumatoid arthritis. *Mult Scler* 2016;22:254–256.

Additional references e1-e74 available at: <http://links.lww.com/NXI/A332>.

Neurology[®] Neuroimmunology & Neuroinflammation

Intermediate uveitis associated with MS: Diagnosis, clinical features, pathogenic mechanisms, and recommendations for management

Alan Abraham, Lindsay Nicholson, Andrew Dick, et al.

Neurol Neuroimmunol Neuroinflamm 2021;8;

DOI 10.1212/NXI.0000000000000909

This information is current as of October 30, 2020

Updated Information & Services	including high resolution figures, can be found at: http://nn.neurology.org/content/8/1/e909.full.html
References	This article cites 50 articles, 7 of which you can access for free at: http://nn.neurology.org/content/8/1/e909.full.html##ref-list-1
Subspecialty Collections	This article, along with others on similar topics, appears in the following collection(s): All Immunology http://nn.neurology.org/cgi/collection/all_immunology All Neuro-ophthalmology http://nn.neurology.org/cgi/collection/all_neuroophthalmology Multiple sclerosis http://nn.neurology.org/cgi/collection/multiple_sclerosis
Permissions & Licensing	Information about reproducing this article in parts (figures, tables) or in its entirety can be found online at: http://nn.neurology.org/misc/about.xhtml#permissions
Reprints	Information about ordering reprints can be found online: http://nn.neurology.org/misc/addir.xhtml#reprintsus

Neurol Neuroimmunol Neuroinflamm is an official journal of the American Academy of Neurology. Published since April 2014, it is an open-access, online-only, continuous publication journal. Copyright Copyright © 2020 The Author(s). Published by Wolters Kluwer Health, Inc. on behalf of the American Academy of Neurology.. All rights reserved. Online ISSN: 2332-7812.

